ECG!!!!

MACARENA PALLAS RODRÍGUEZ
R1 C.S. ELVIÑA



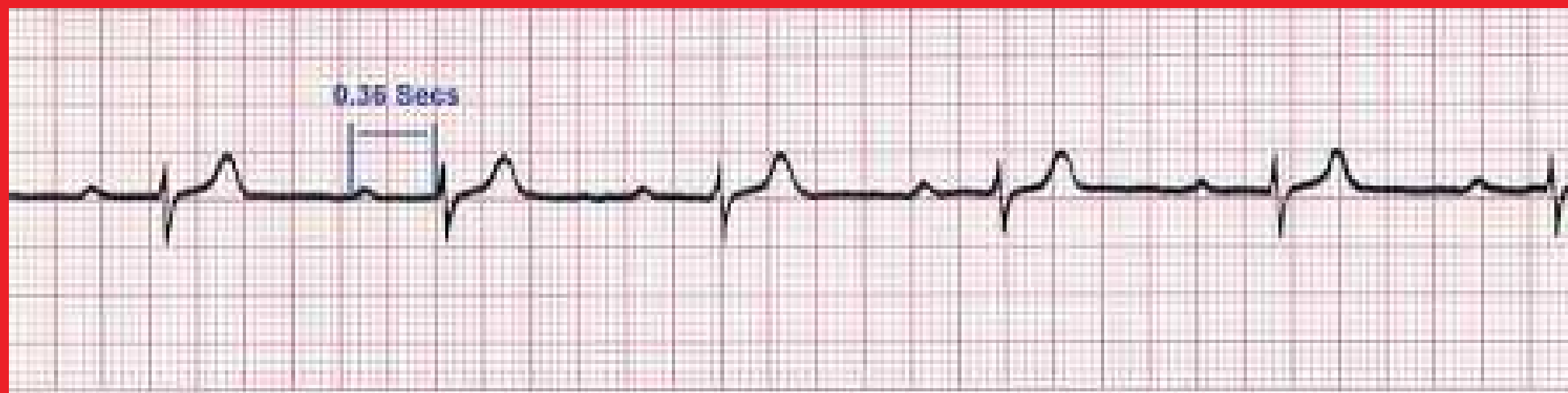

BLOQUEO AV 1º GRAO





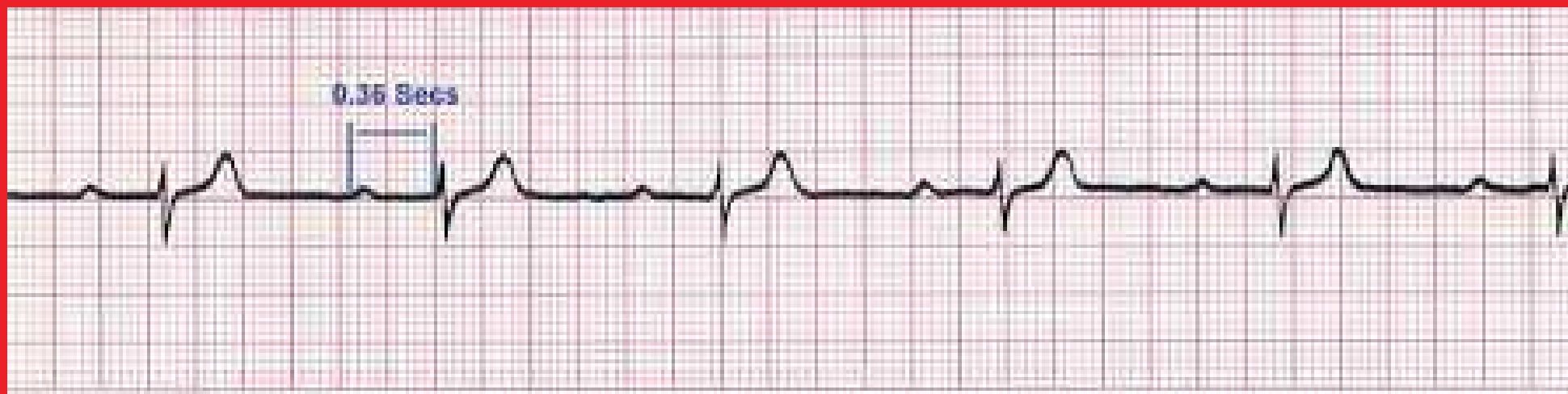

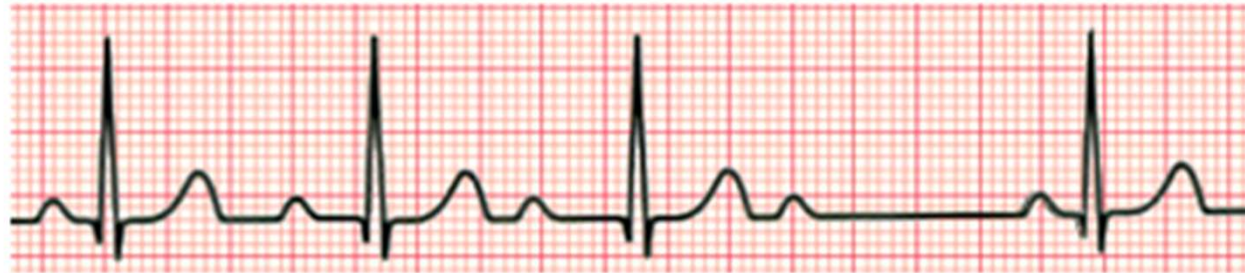

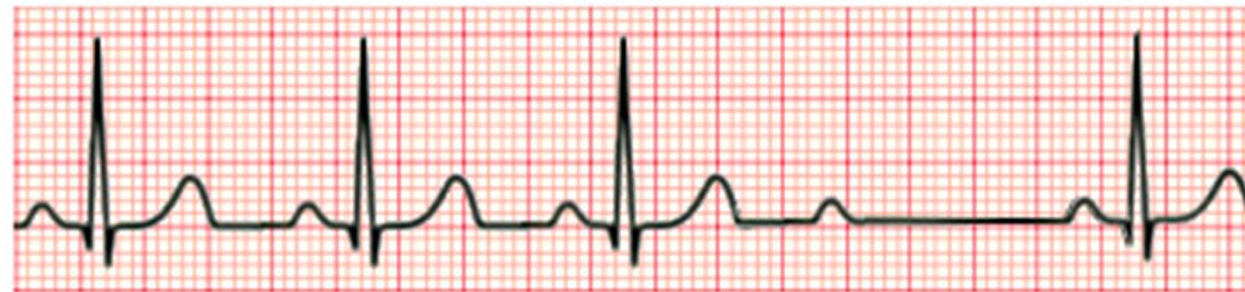

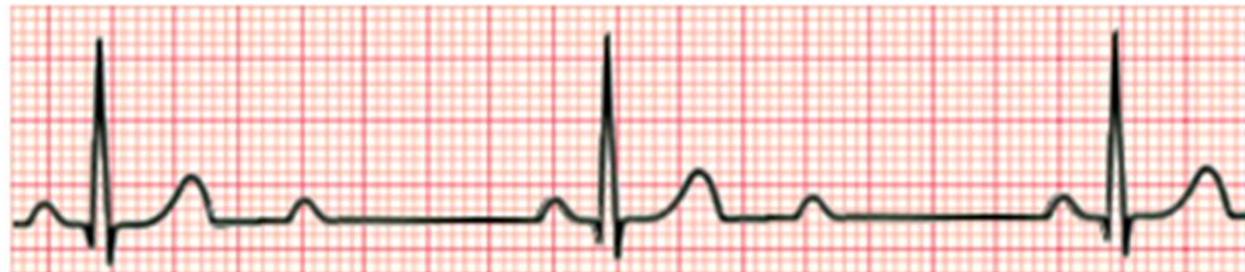

Mobitz I or Wenckebach





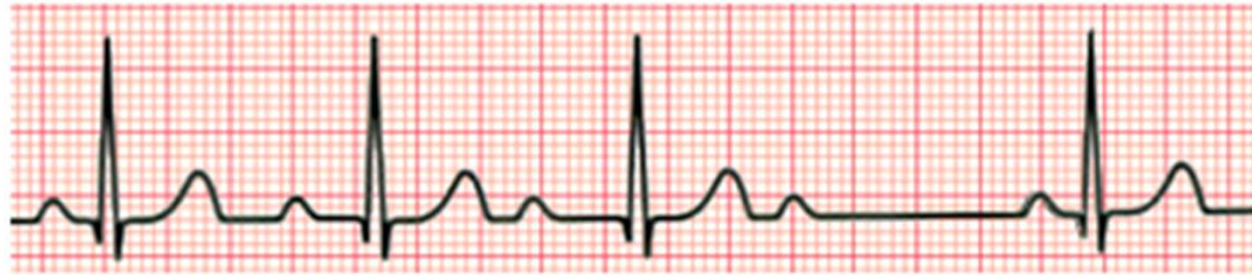

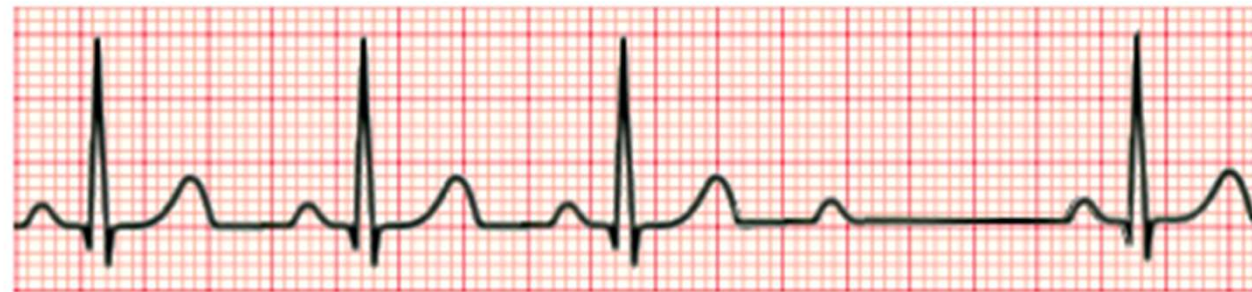

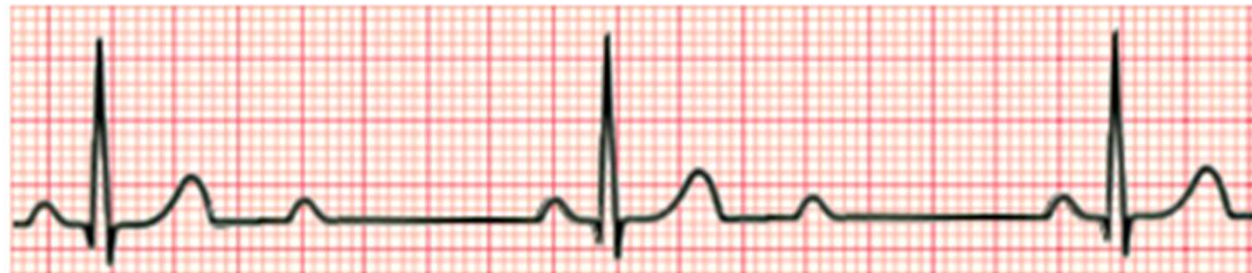

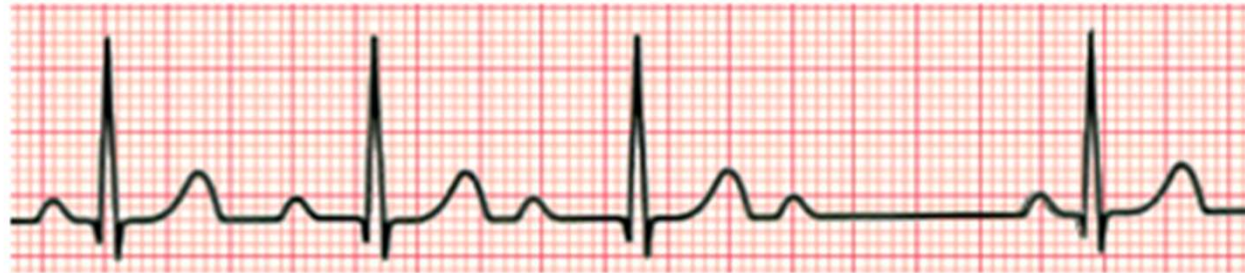

Mobitz II





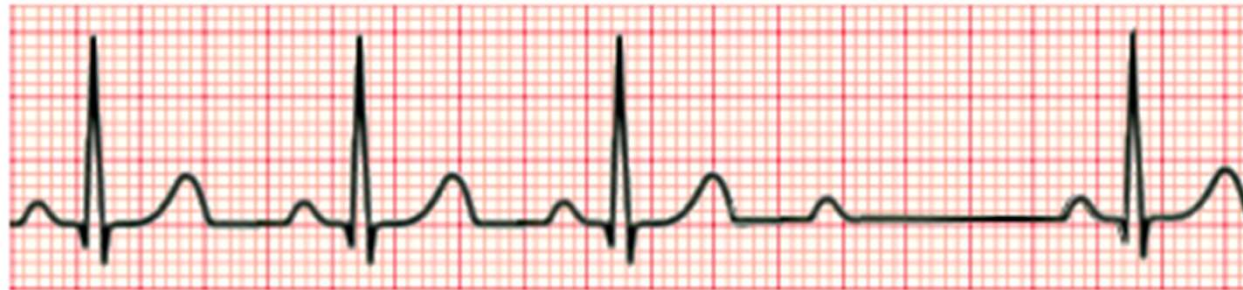

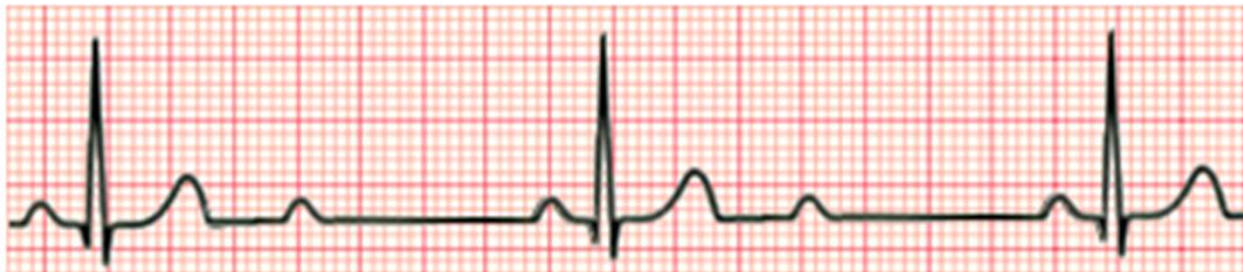

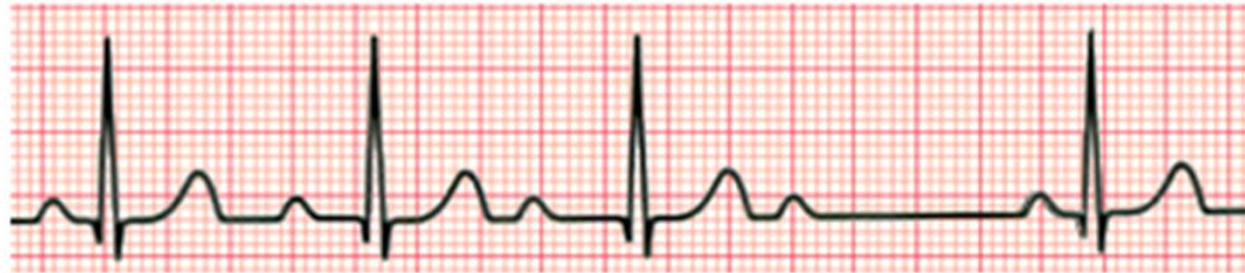

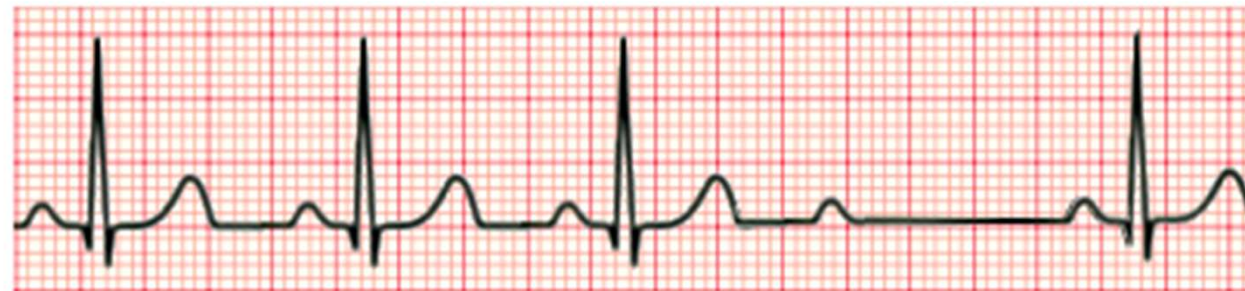

2:1 block



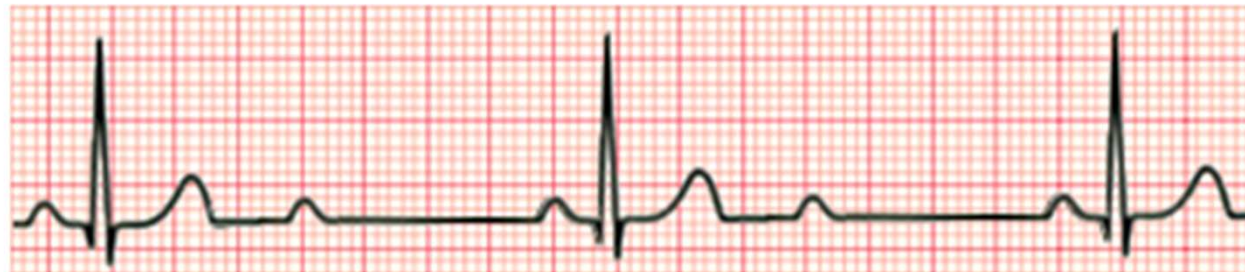

BLOQUEO AV 2º GRAO

Mobitz I or Wenckebach

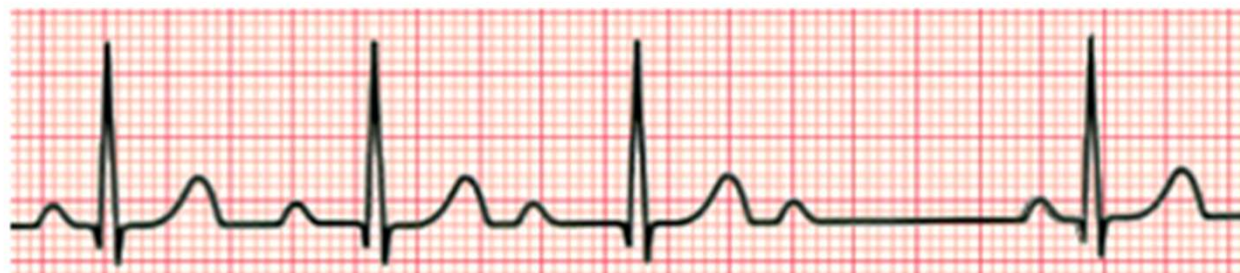

Mobitz II

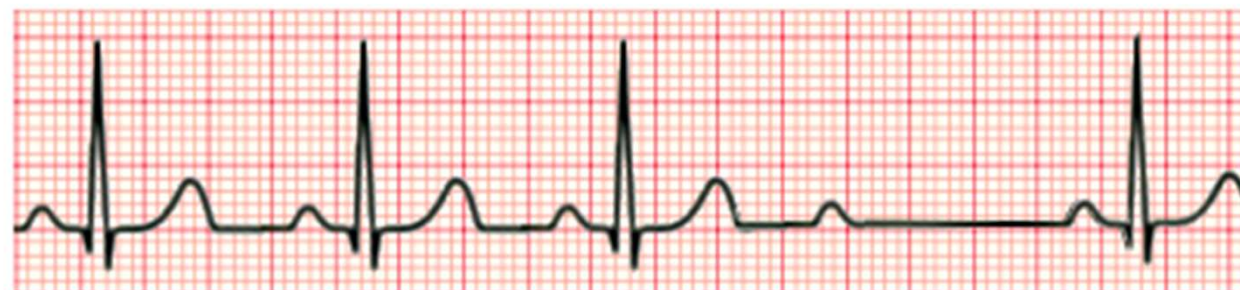

2:1 block

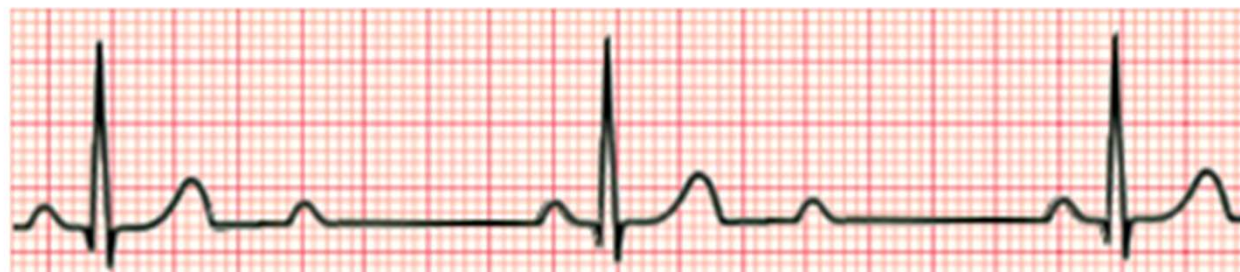

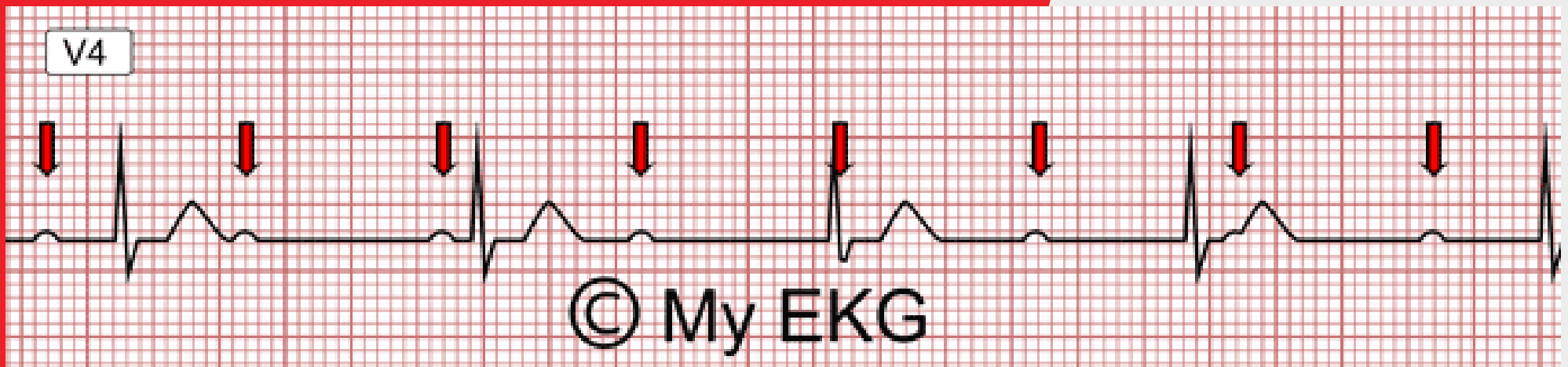

BLOQUEO AV 3º GRAO



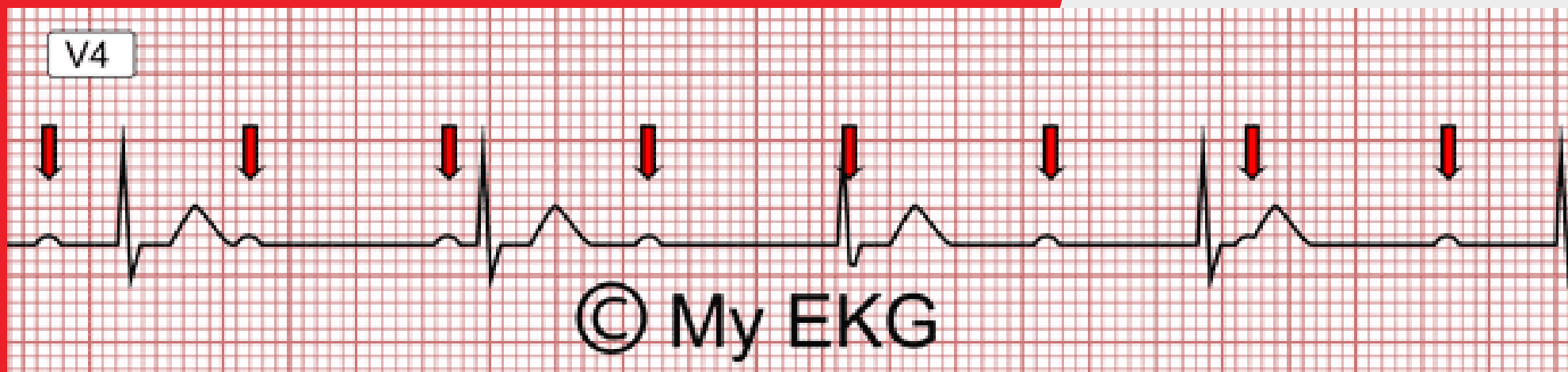

12 derivaciones; colocación estándar



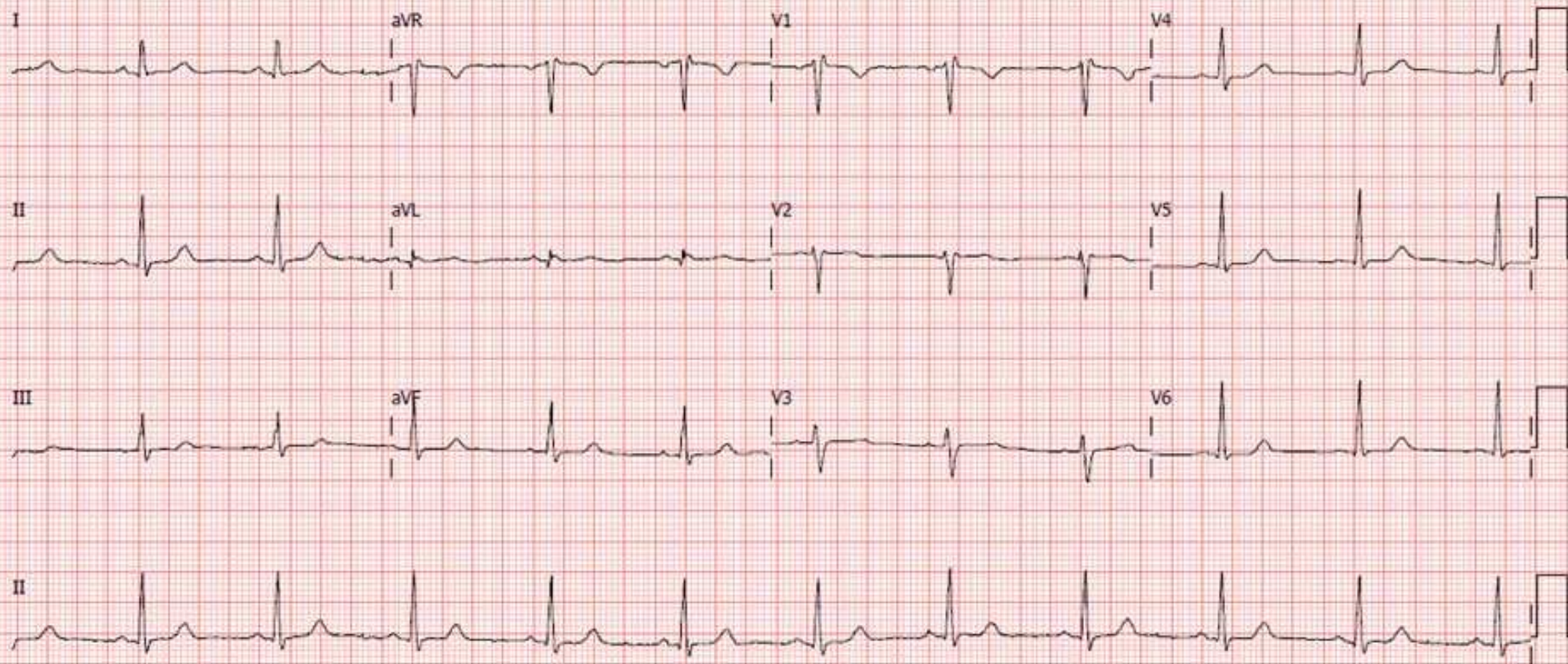

Dispos:

Veloc: 25 mm/s

Miemb: 10 mm/mV

Prec.: 10 mm/mV

F 50~ 0,15-150 Hz

PH10 CL

BLOQUEO RAMA DEREITA?



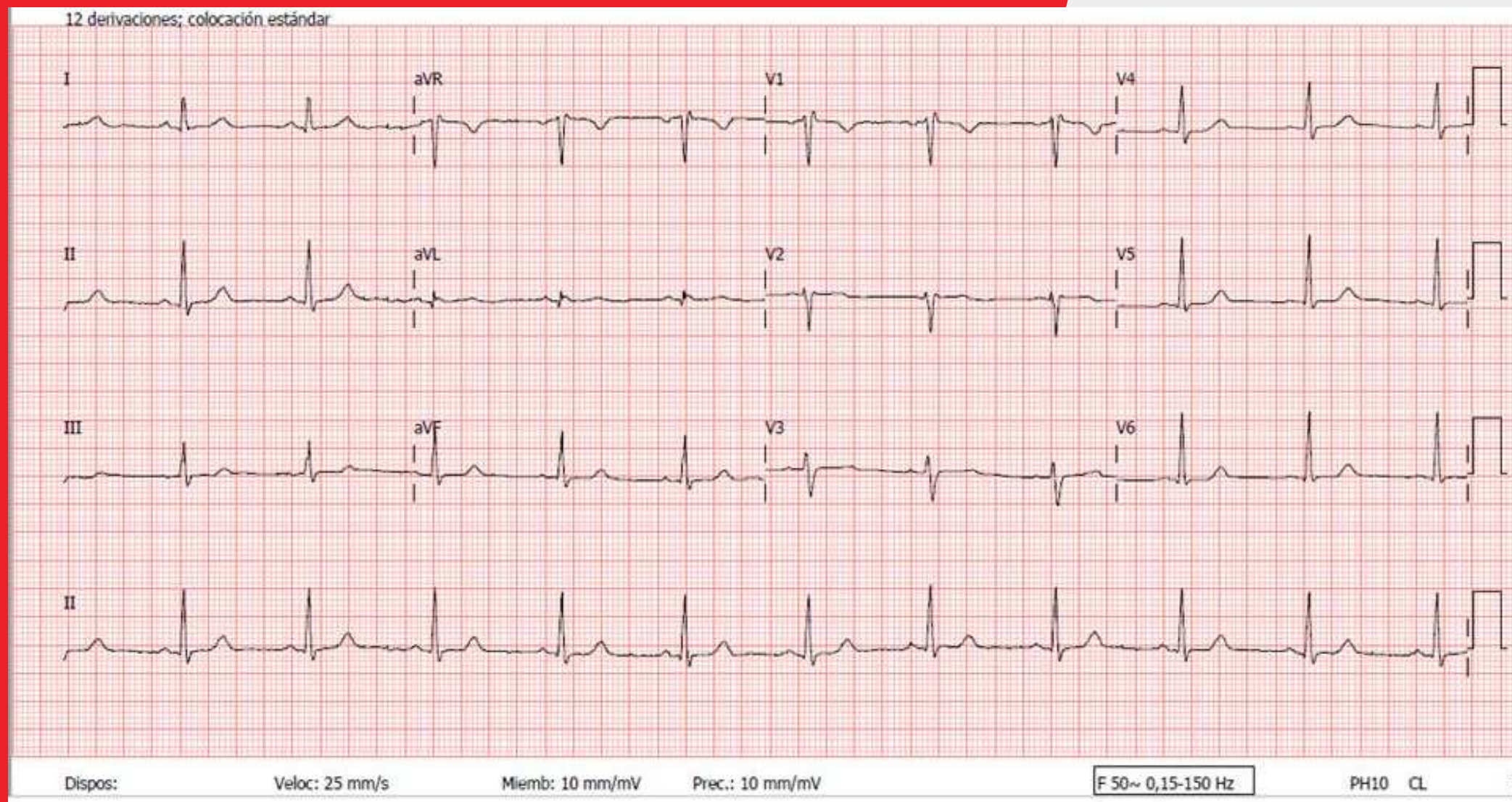

BLOQUEO RAMA DEREITA

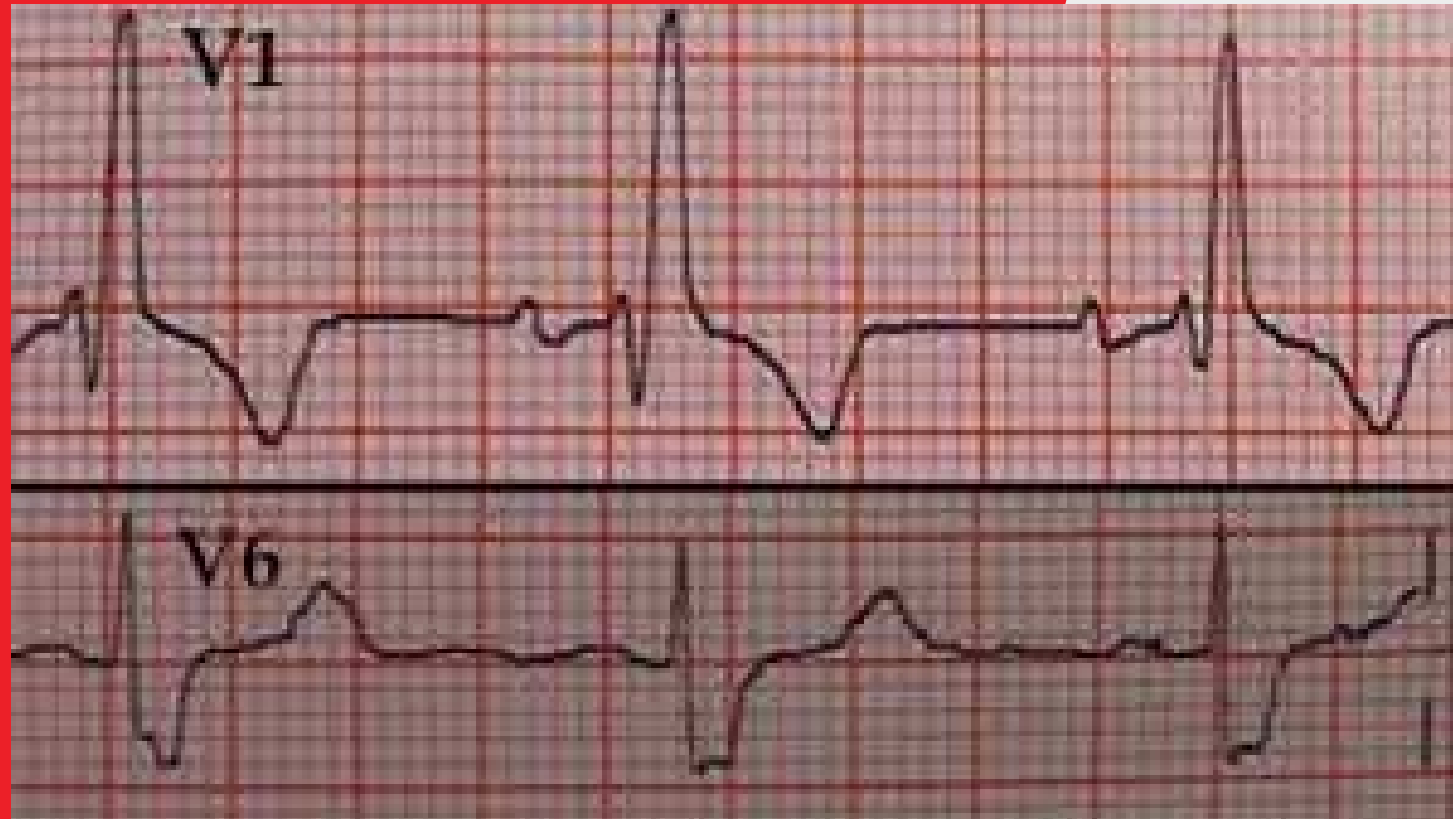

BLOQUEO RAMA DEREITA (coello)

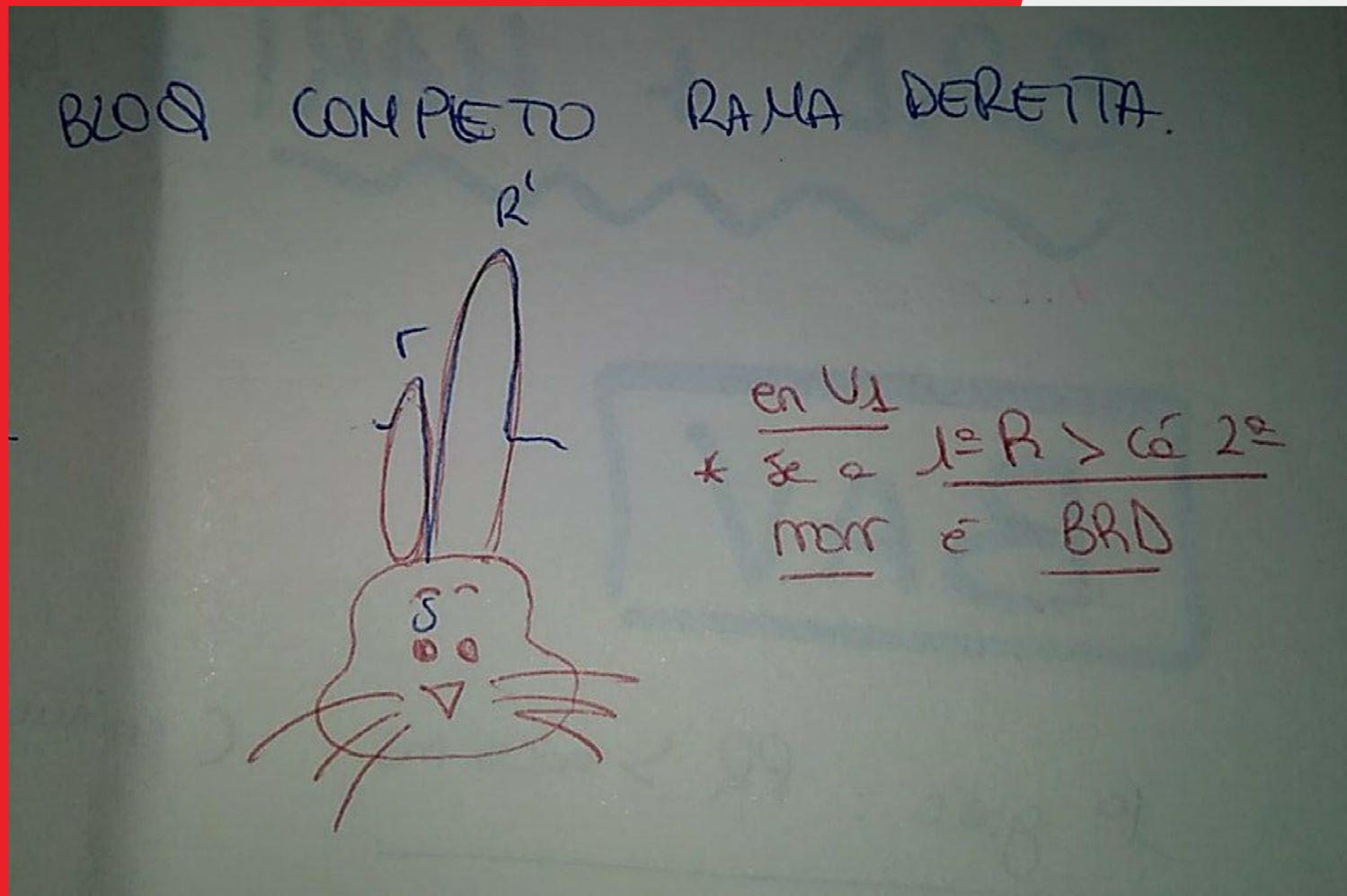

BLOQUEO RAMA DEREITA + IAM SEPTAL (coello)



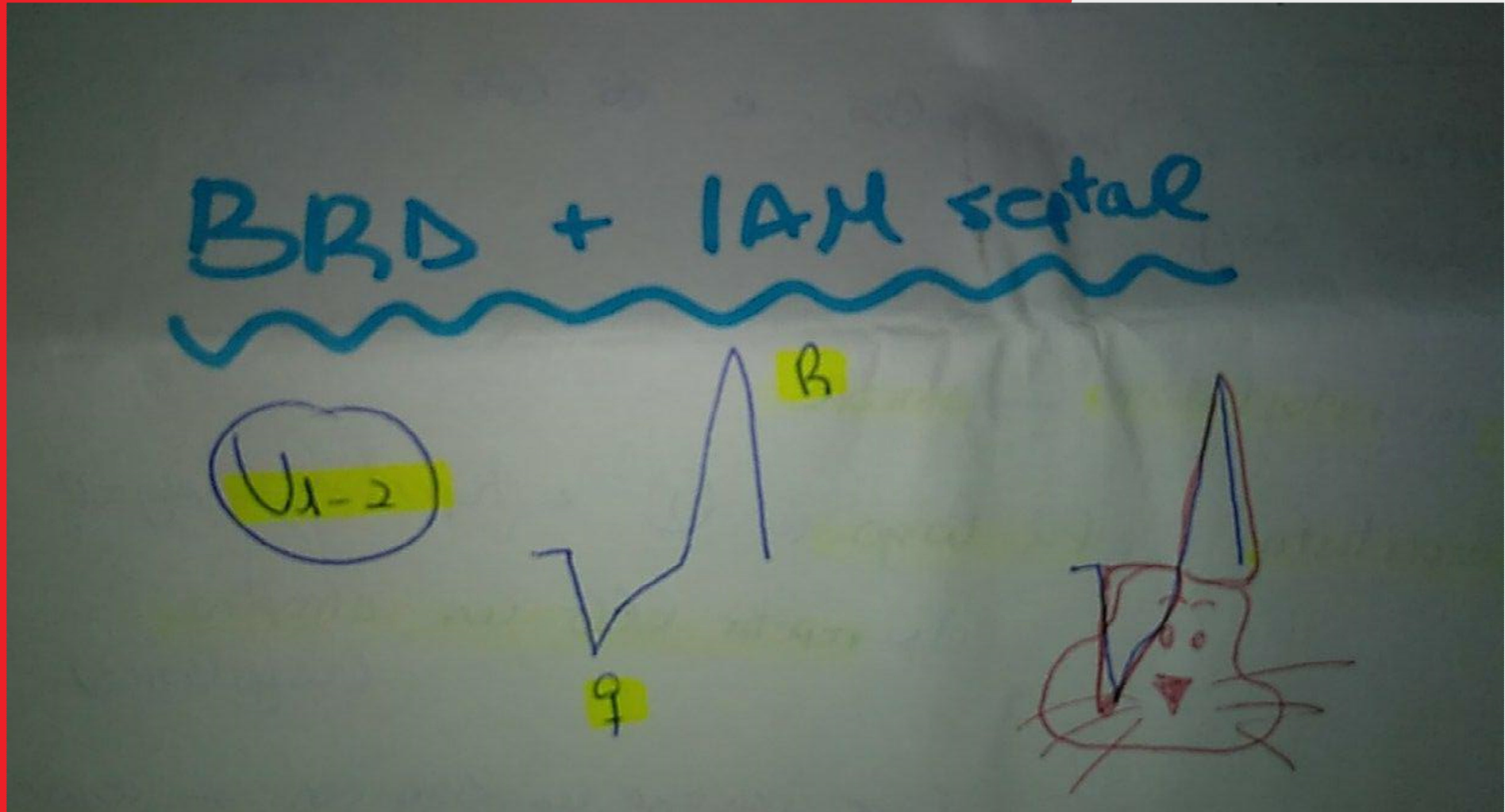

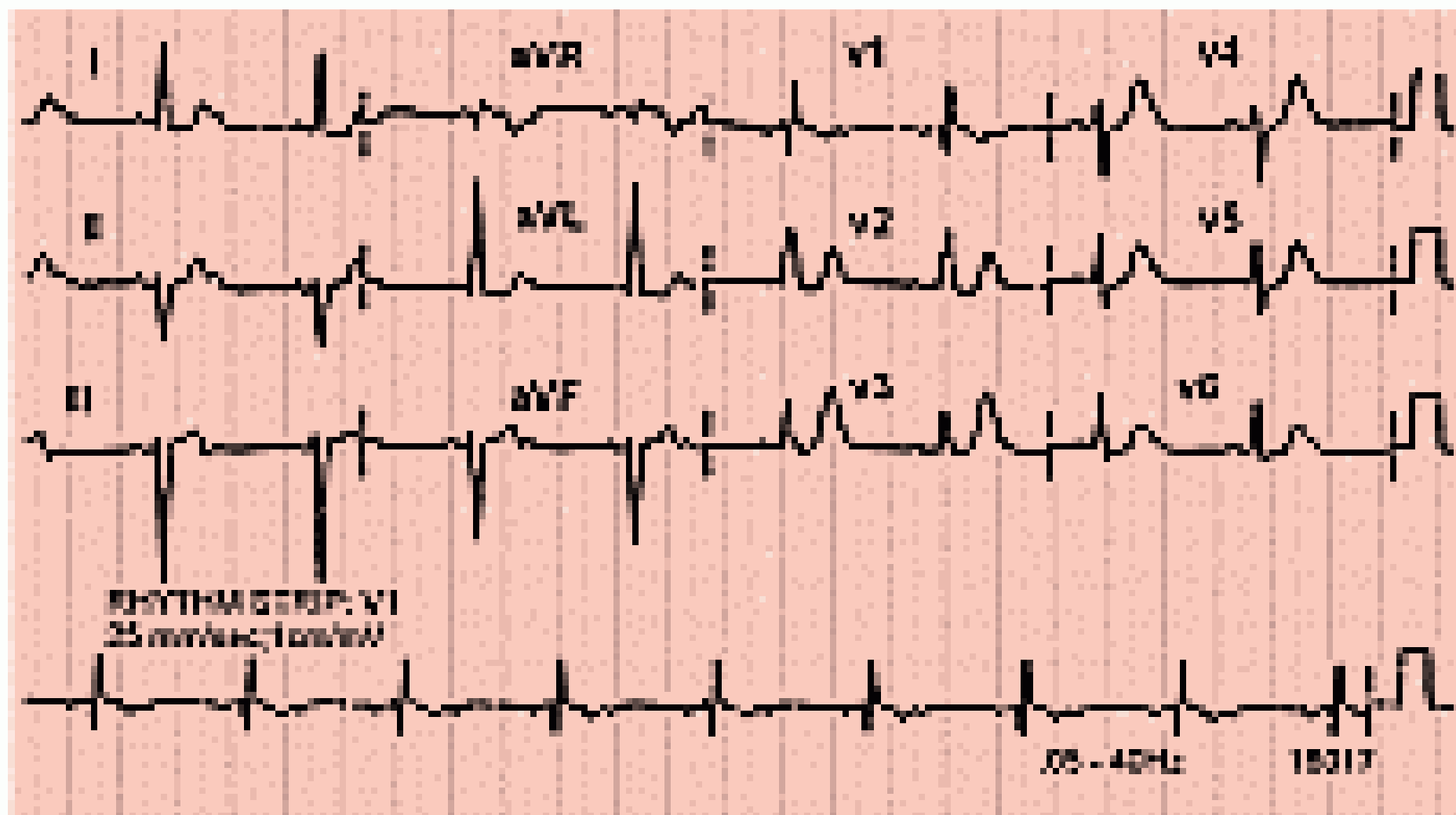

HEMIBLOQUEO ANTERIOR (HARI)





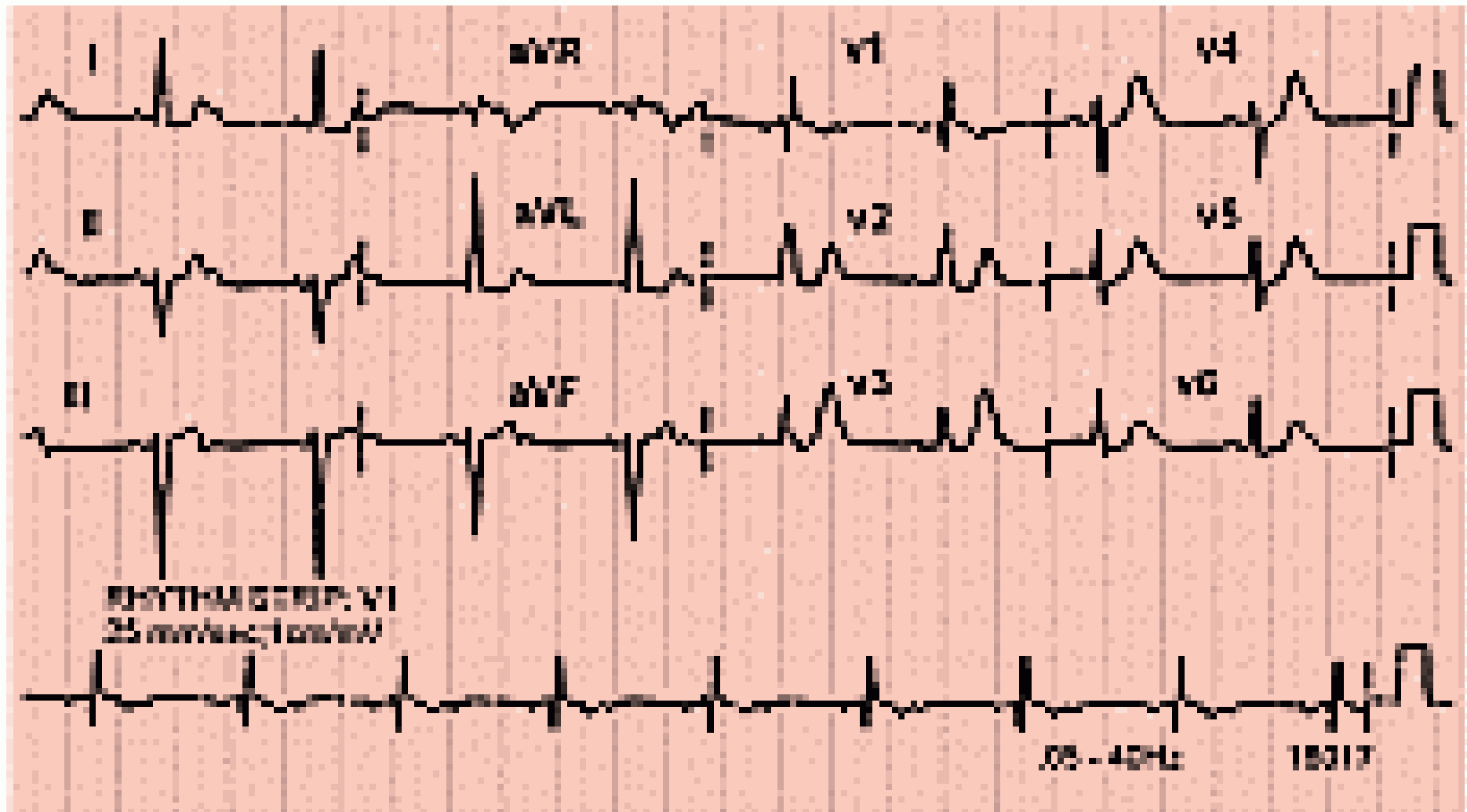

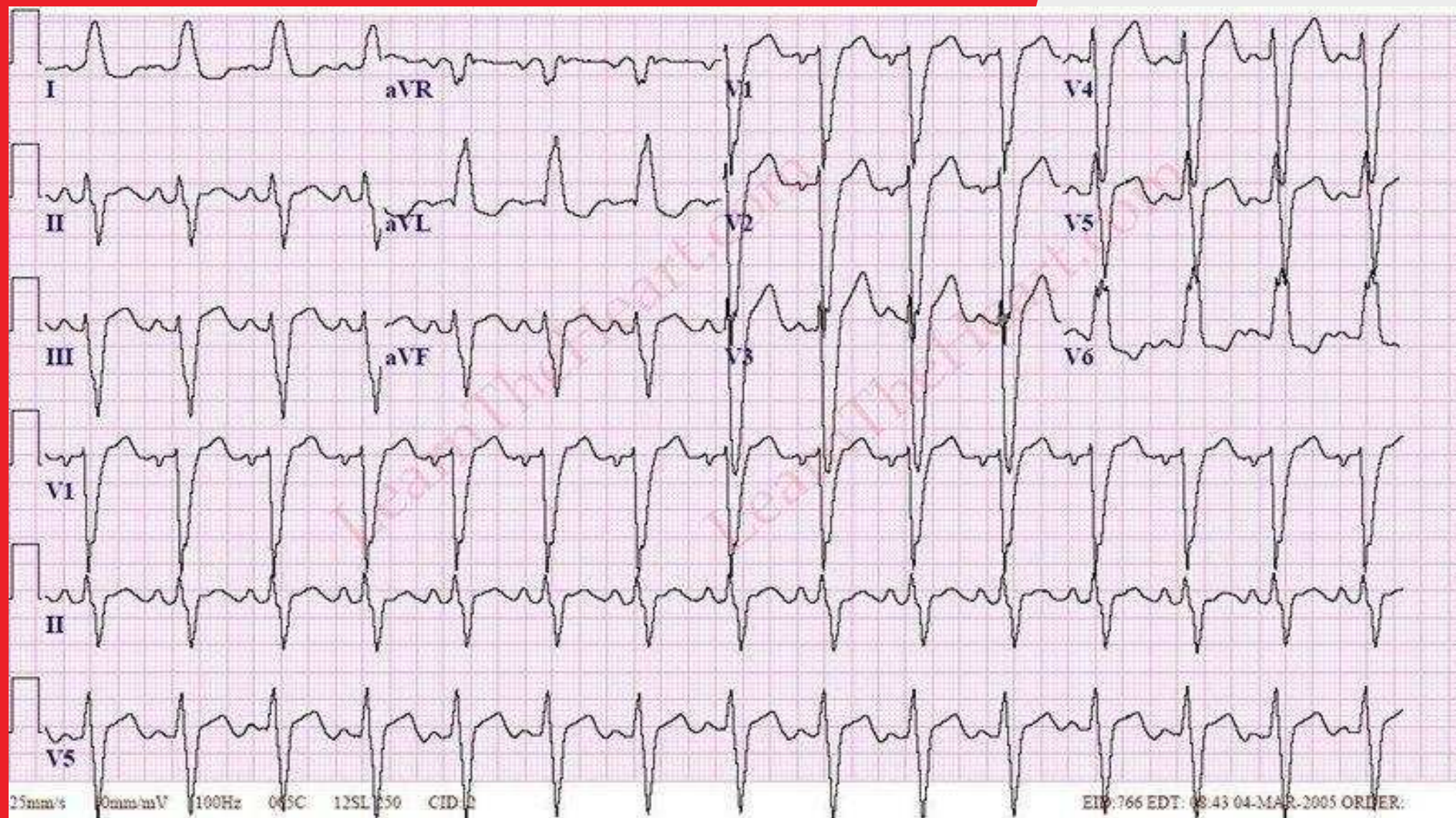

BLOQUEO COMPLETO RAMA ESQUERDA

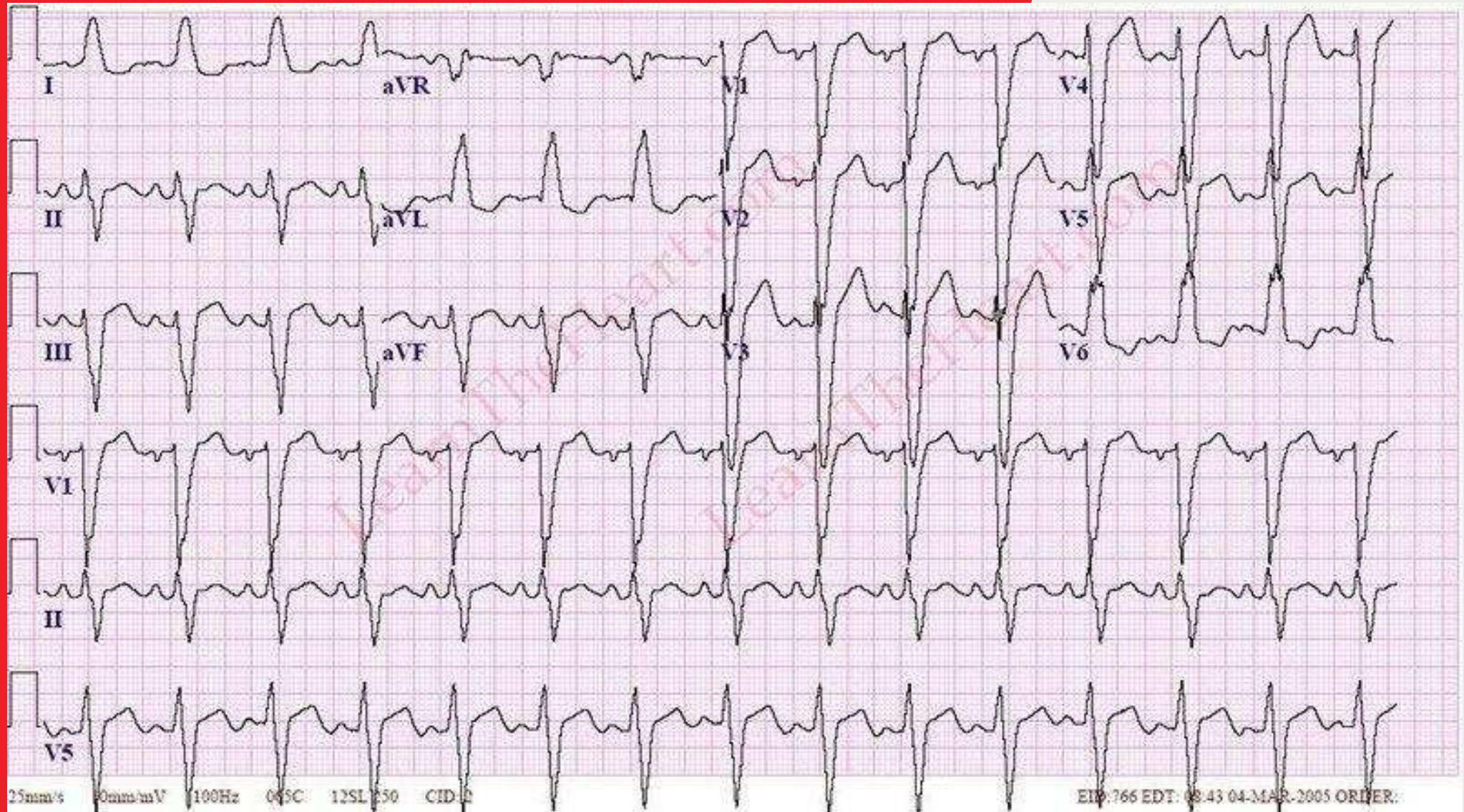

BR 1

V_6

R R'



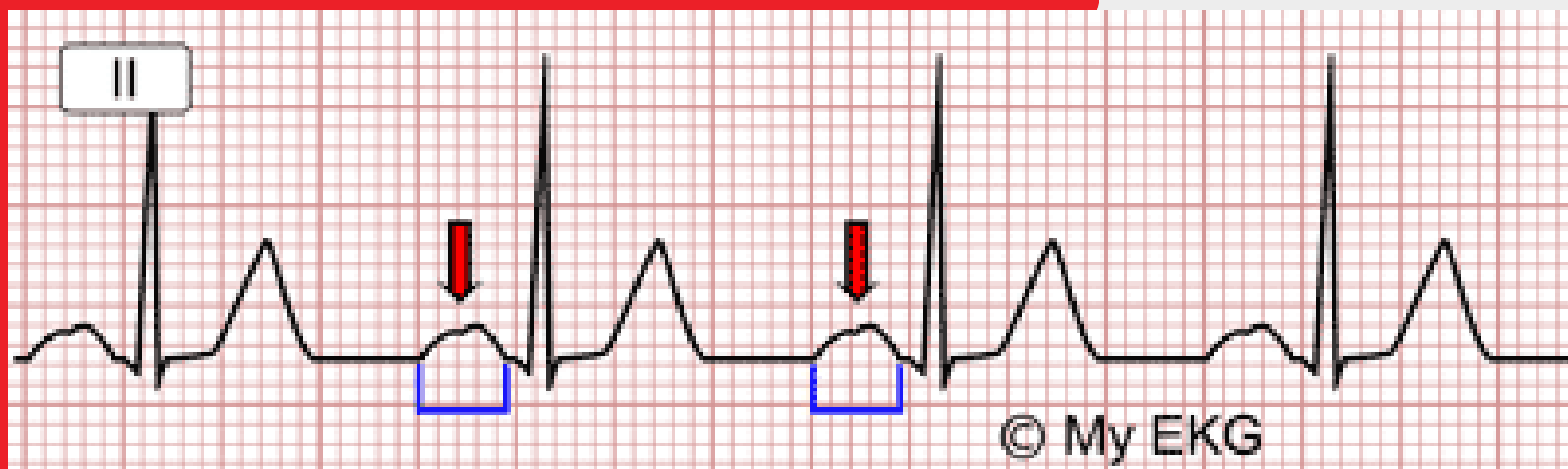

CRECIMENTO AURÍCULA ESQUERDA



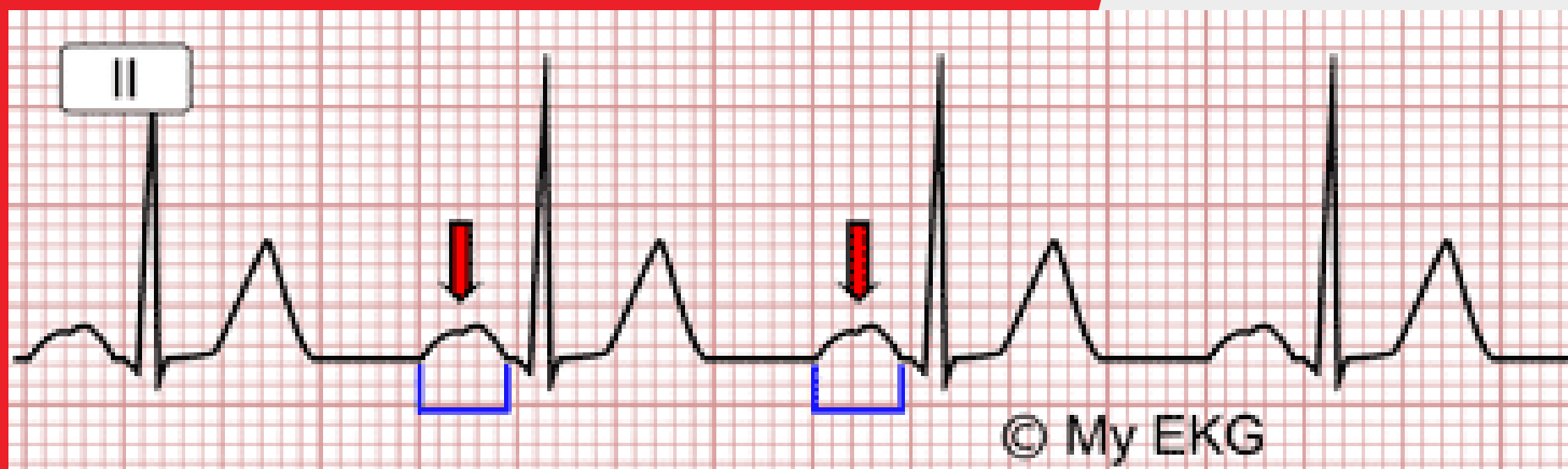

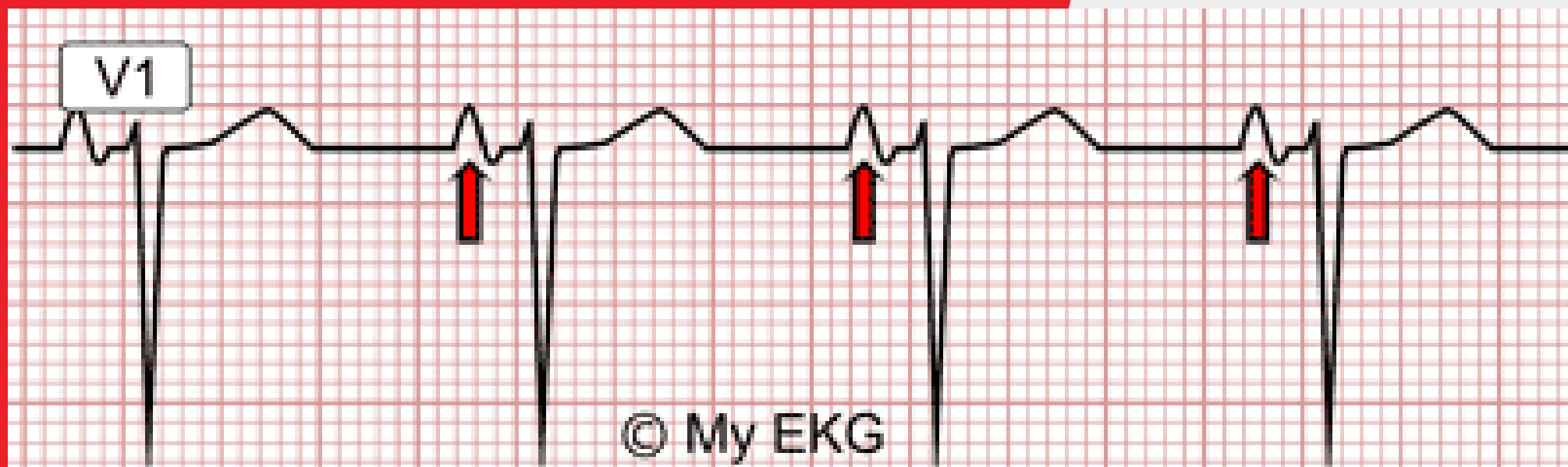

CRECIMENTO AURÍCULA DEREITA



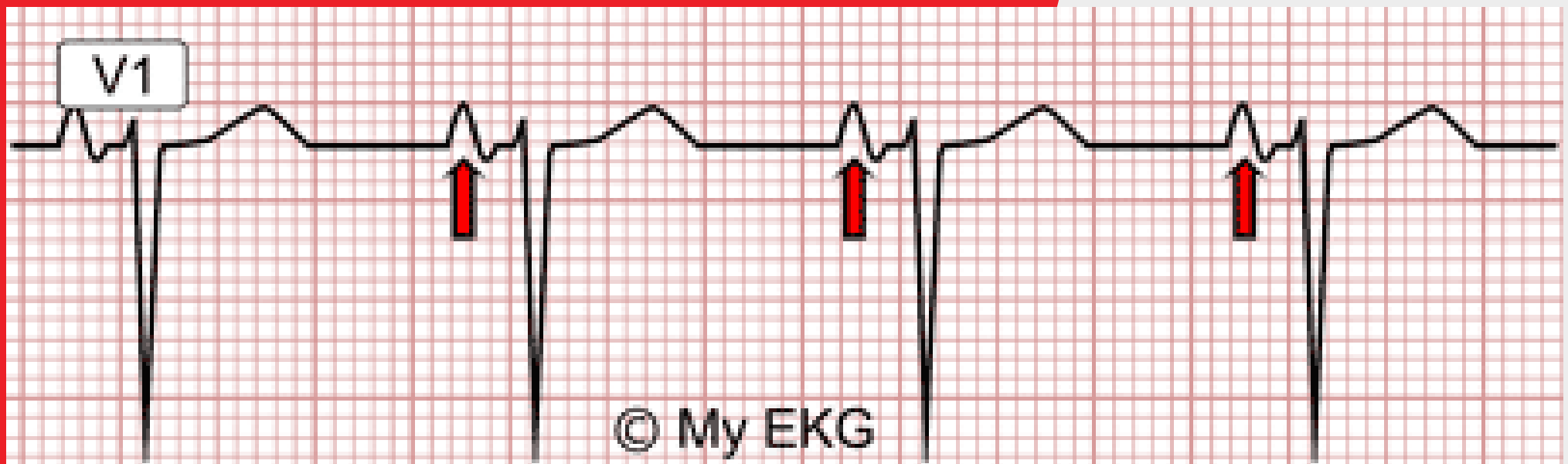

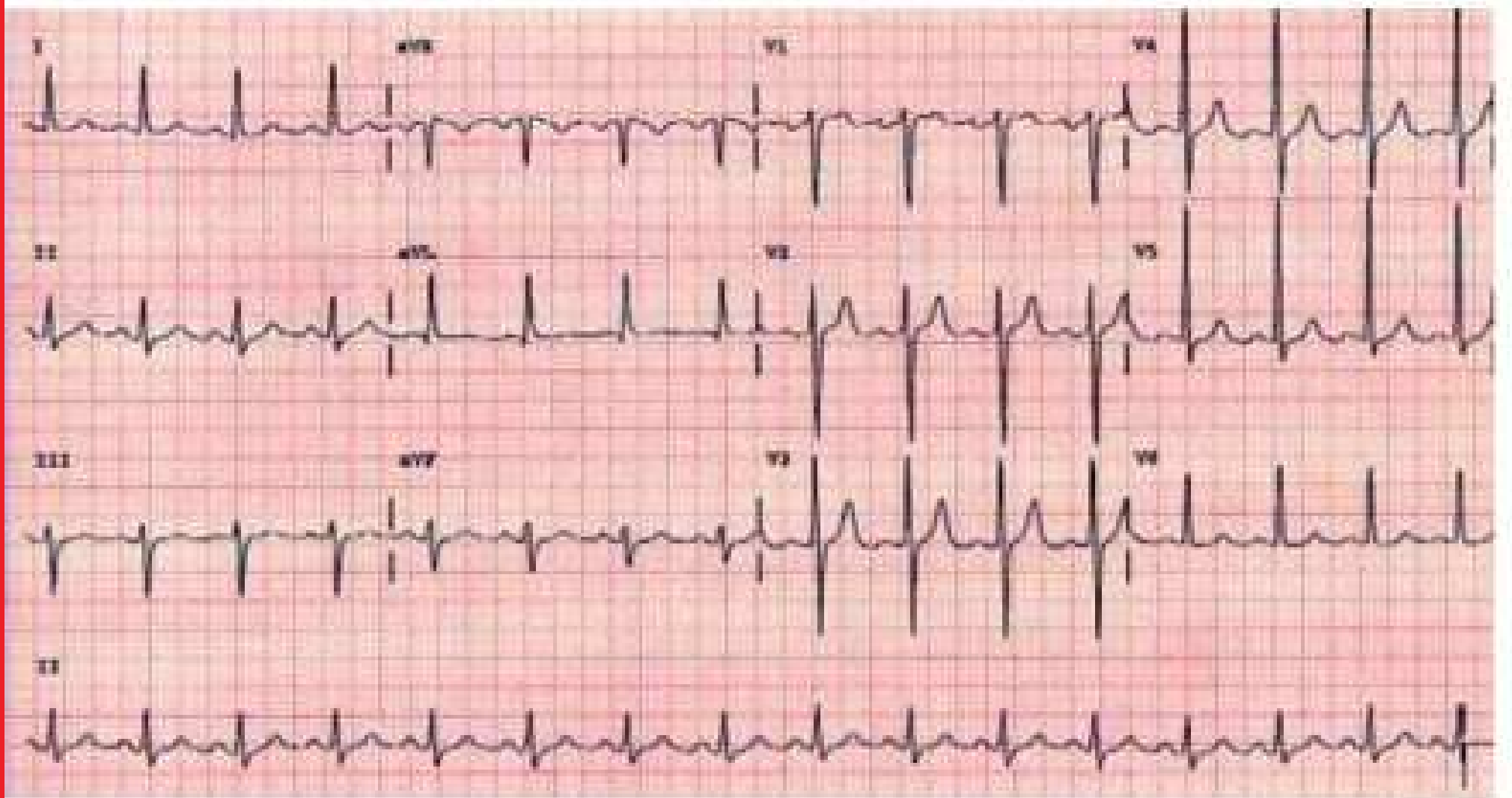

CRECIMENTO VENTRÍCULO ESQUERDO





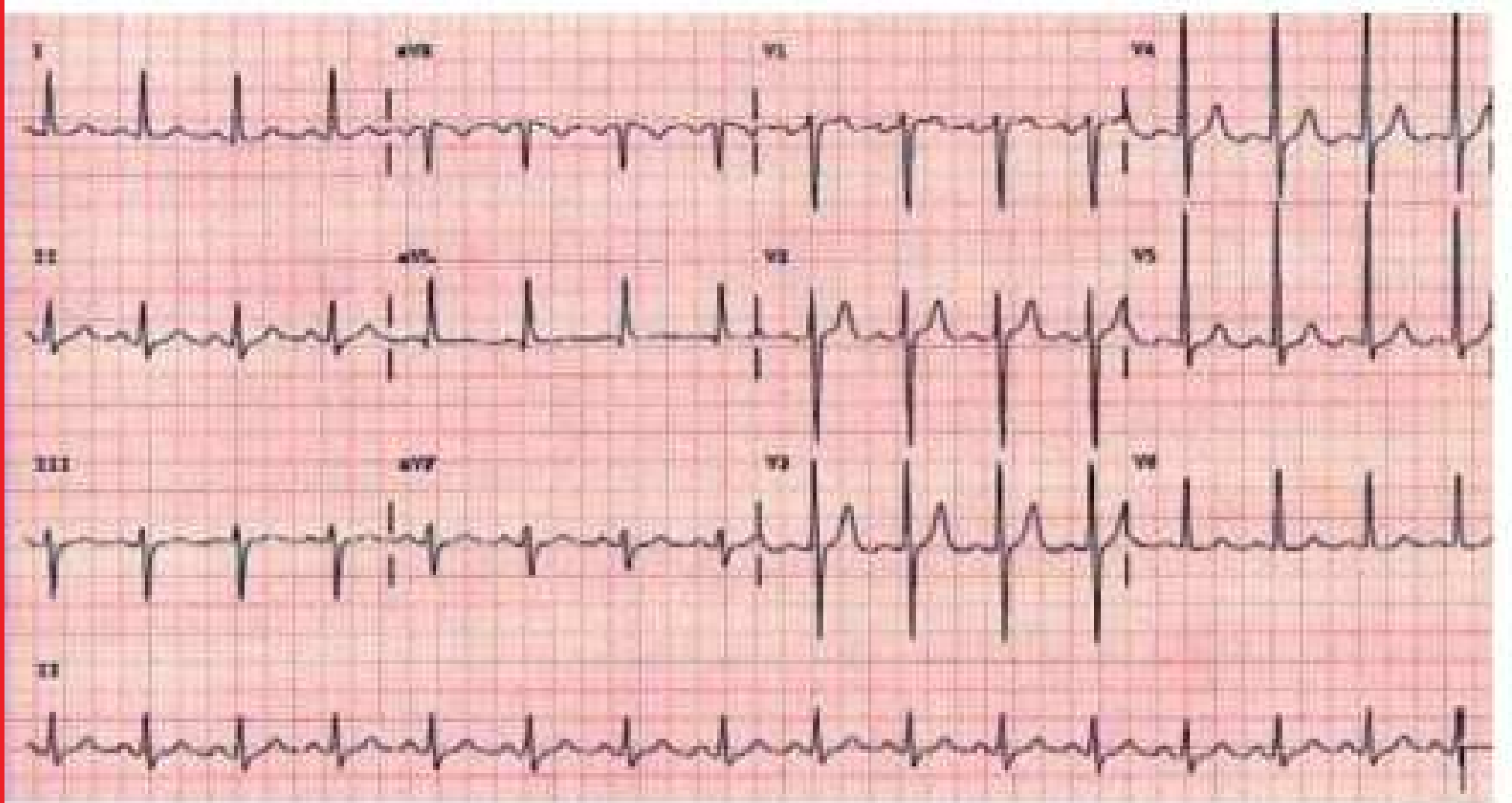

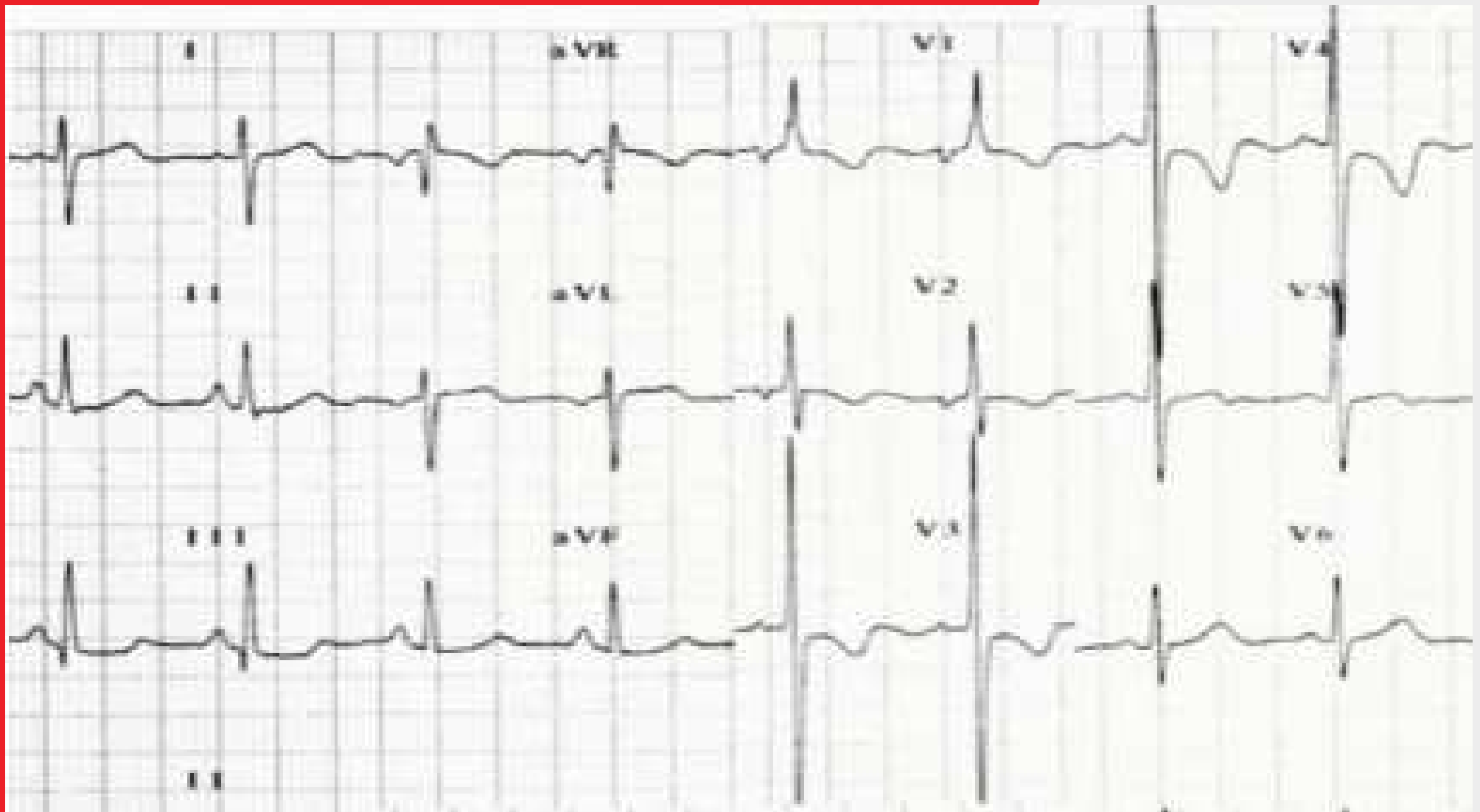

CRECIMENTO VENTRÍCULO DEREITO



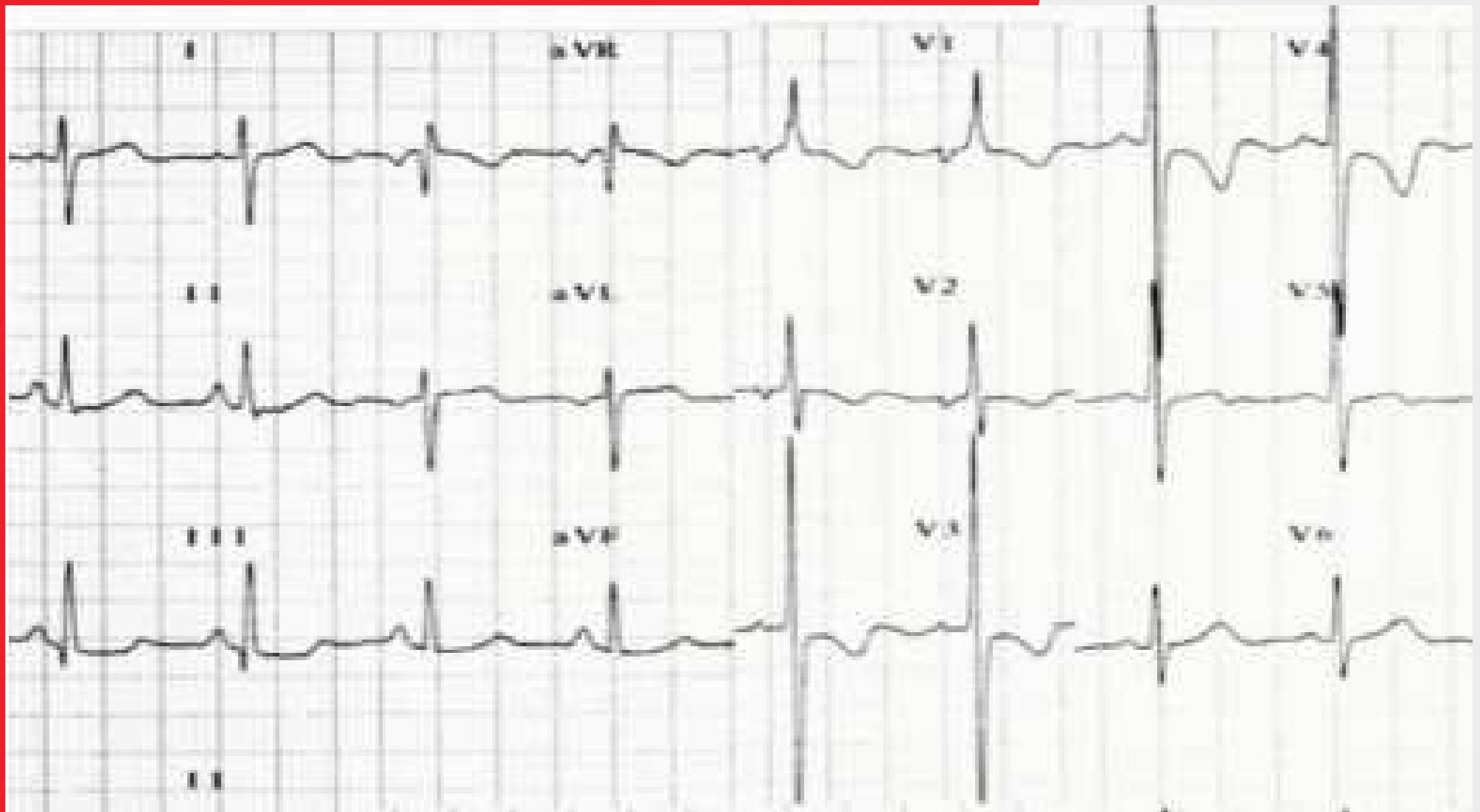

QTc 392

--Axis--

P -48

QRS 77

T 13

- ABNORMAL ECG -

Unconfirmed diagnosis.

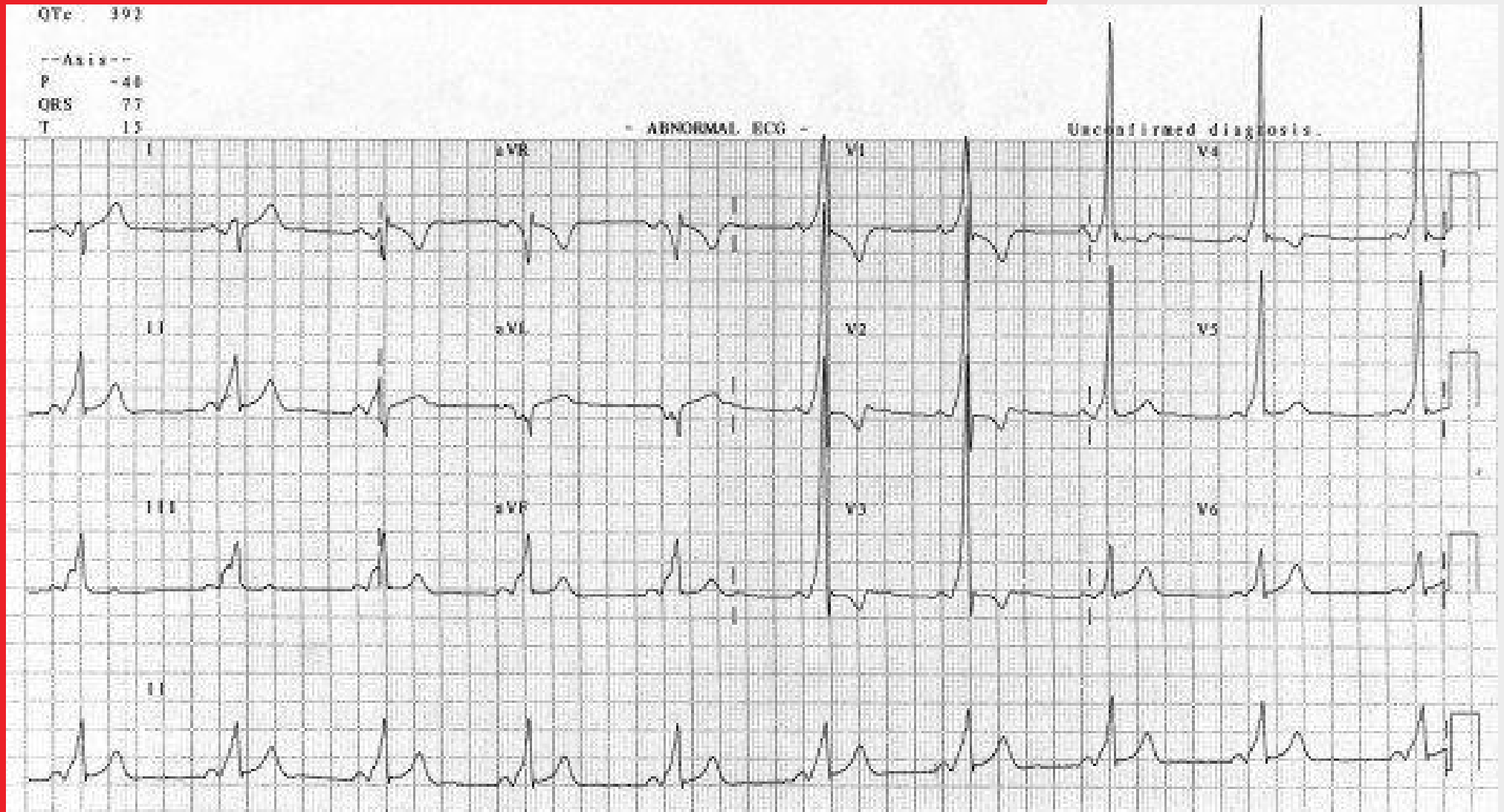

WPW tipo A



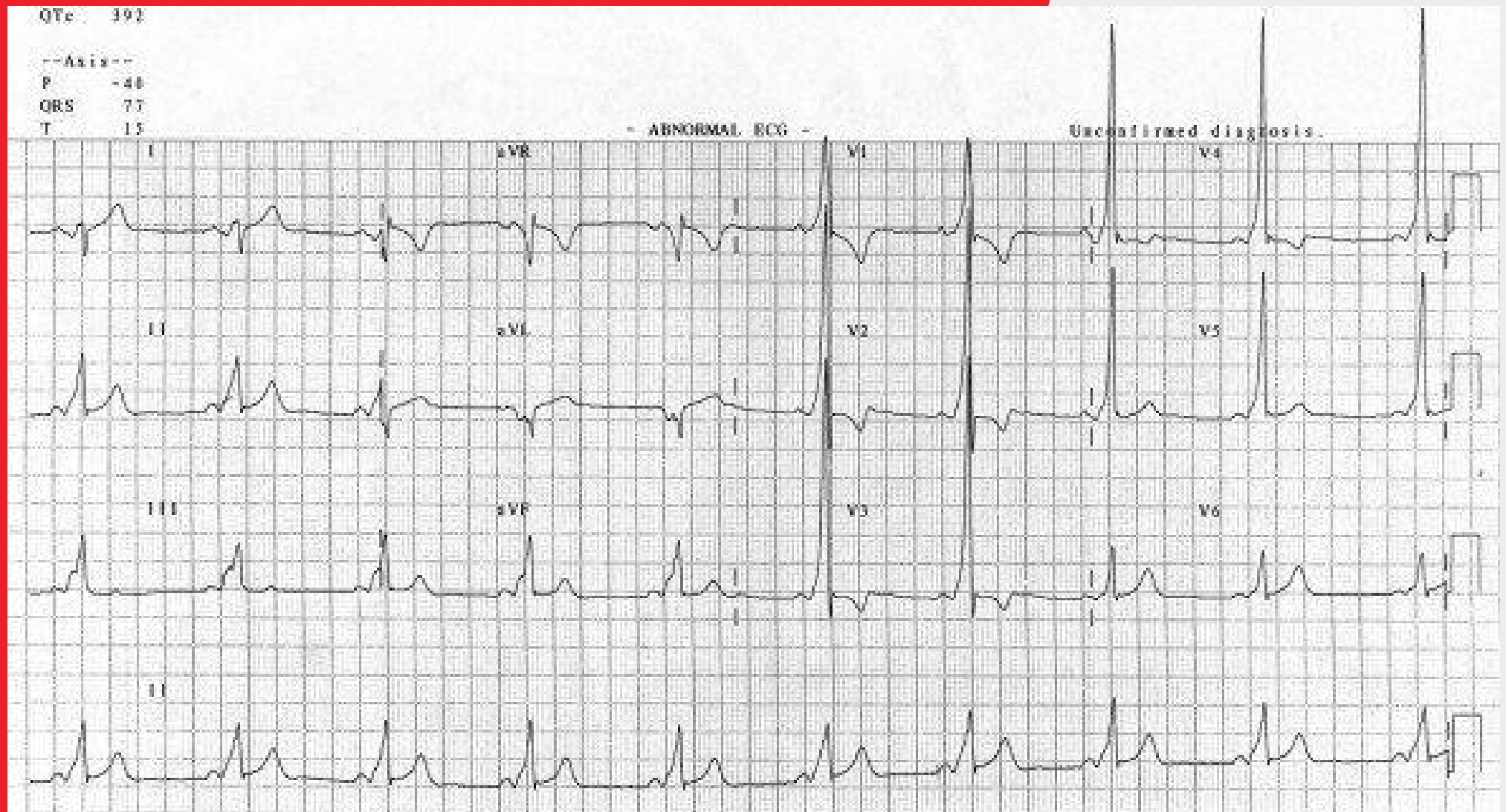

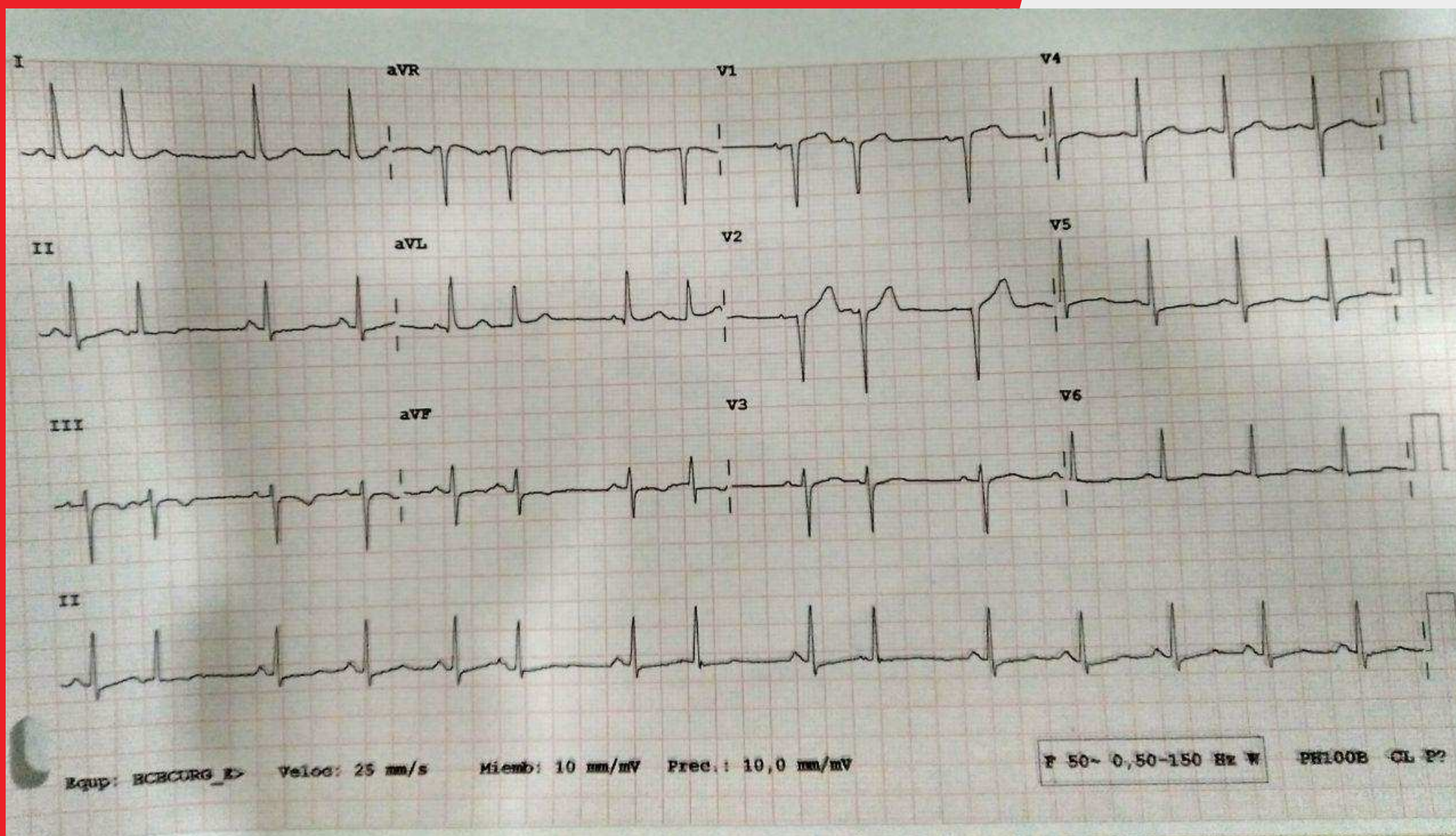

EXTRASÍSTOLES AURICULARES



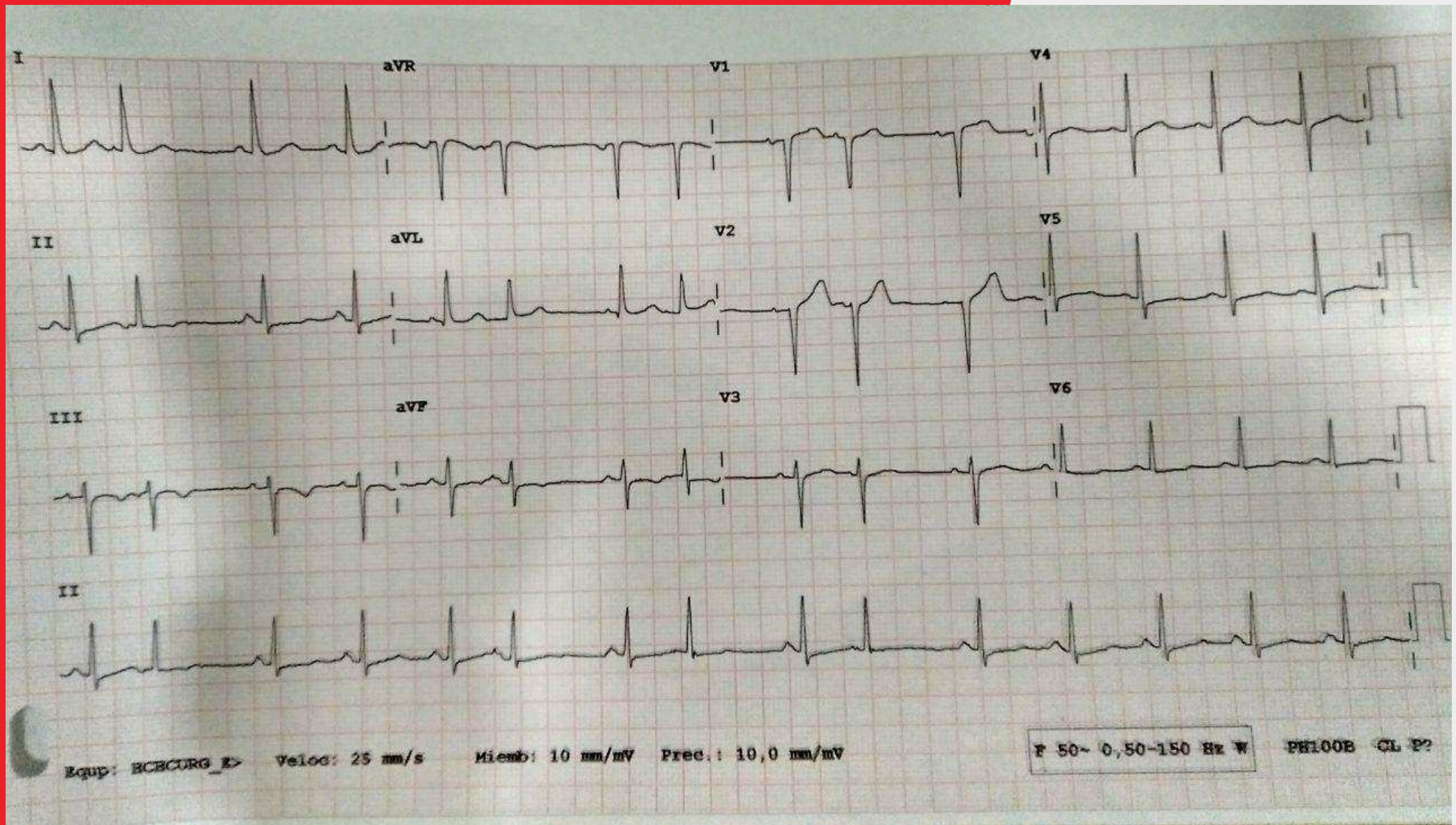

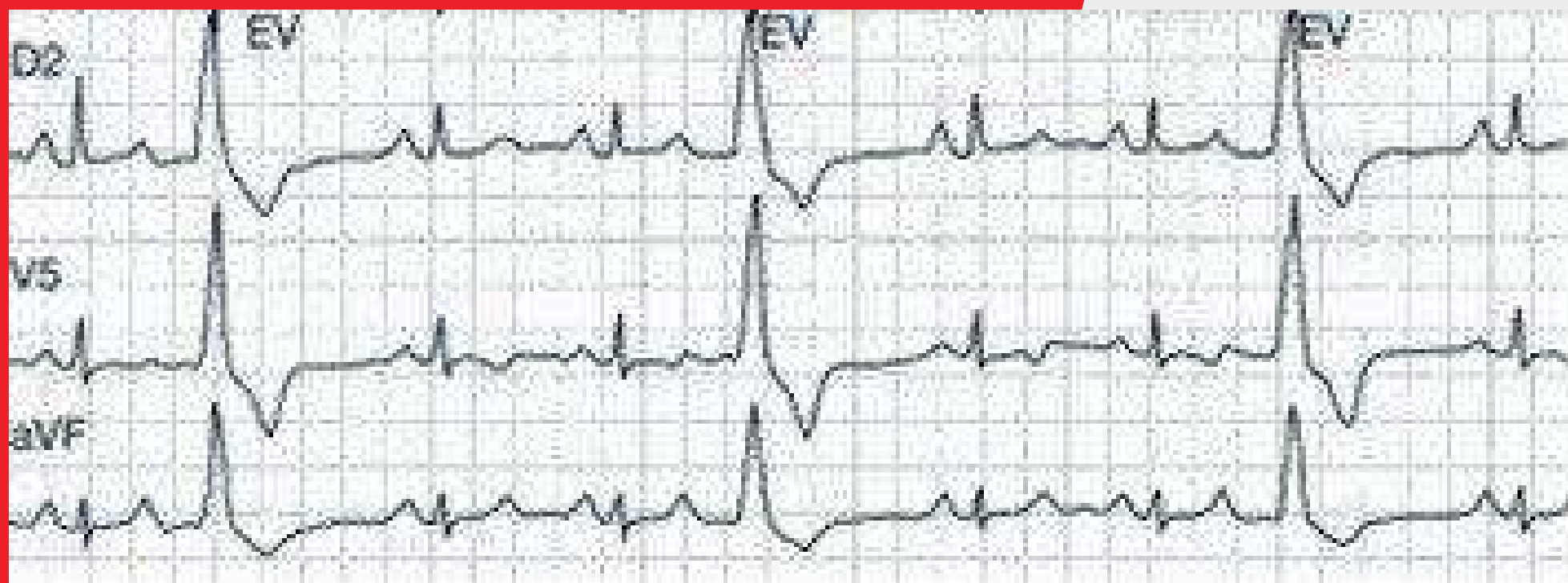

EXTRASÍSTOLES VENTRICULARES





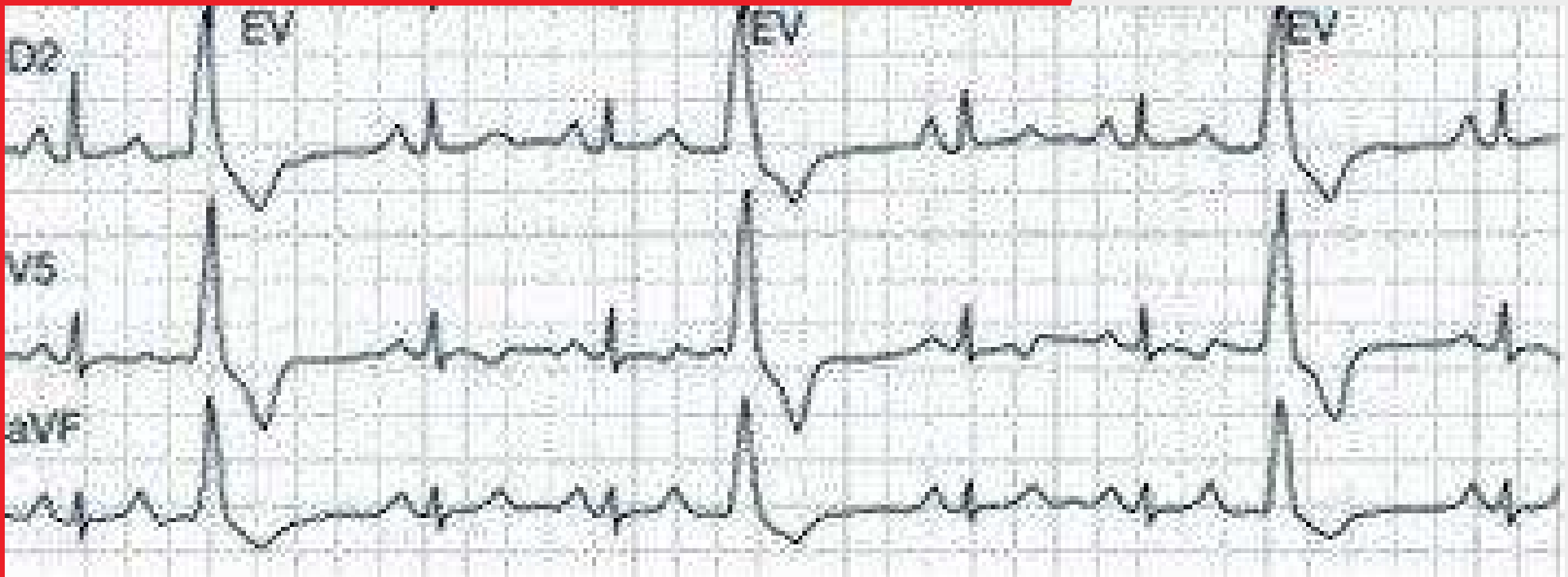

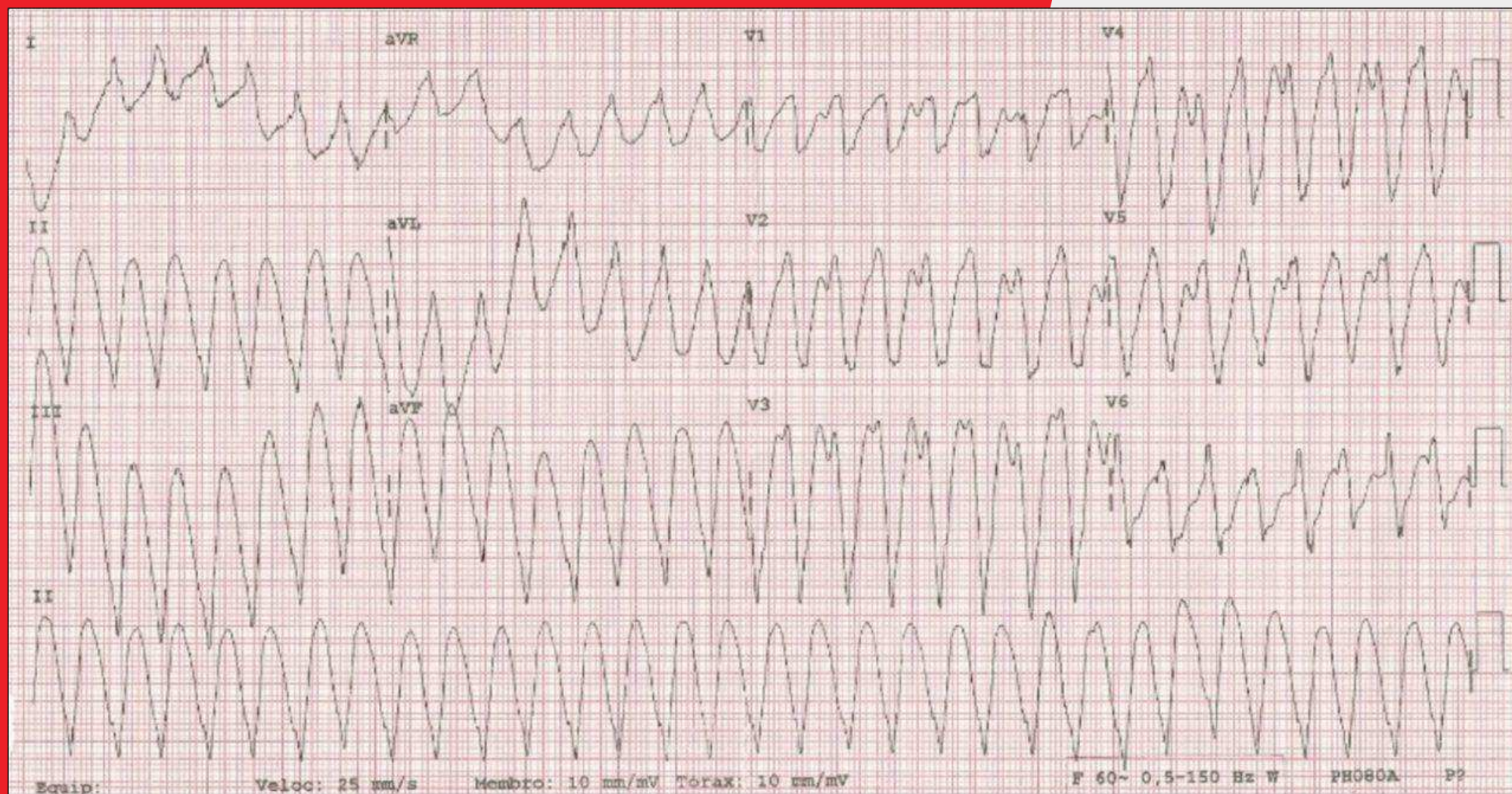

TAQUICARDIA VENTRICULAR



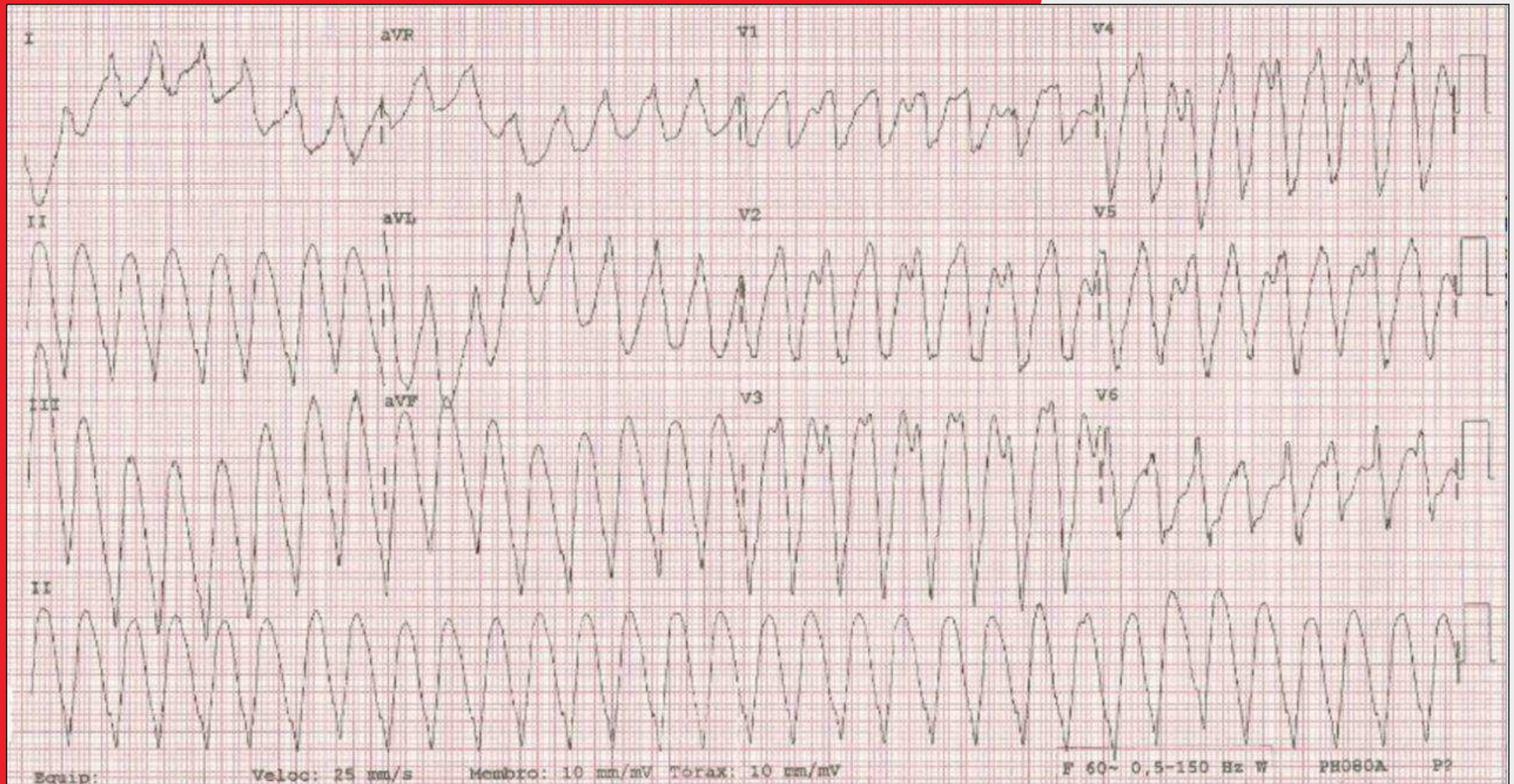

Courtesy of Jason E. Roediger, CCT, CRAT



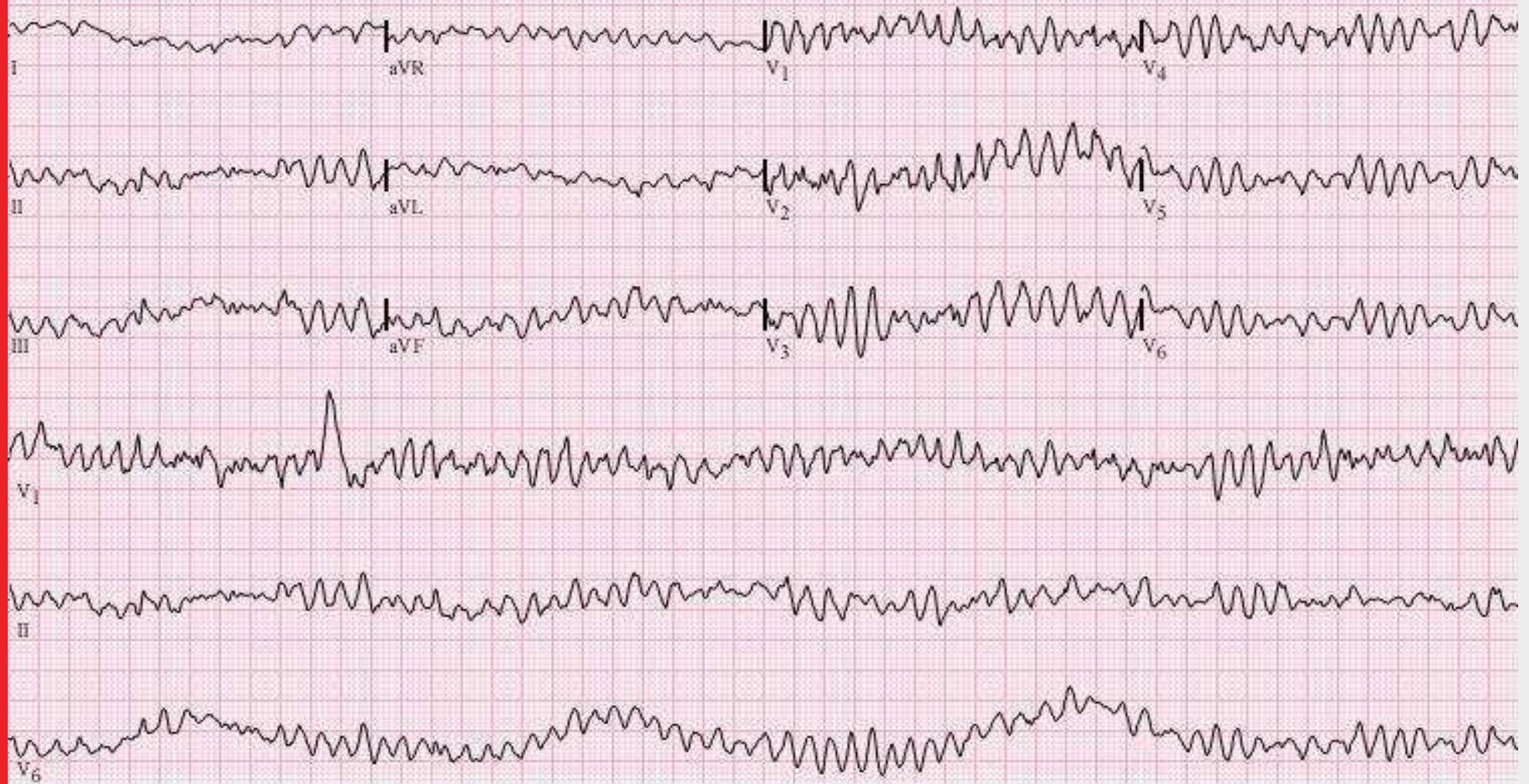

FIBRILACIÓN VENTRICULAR

Courtesy of Jason E. Roediger, CCT, CRAT



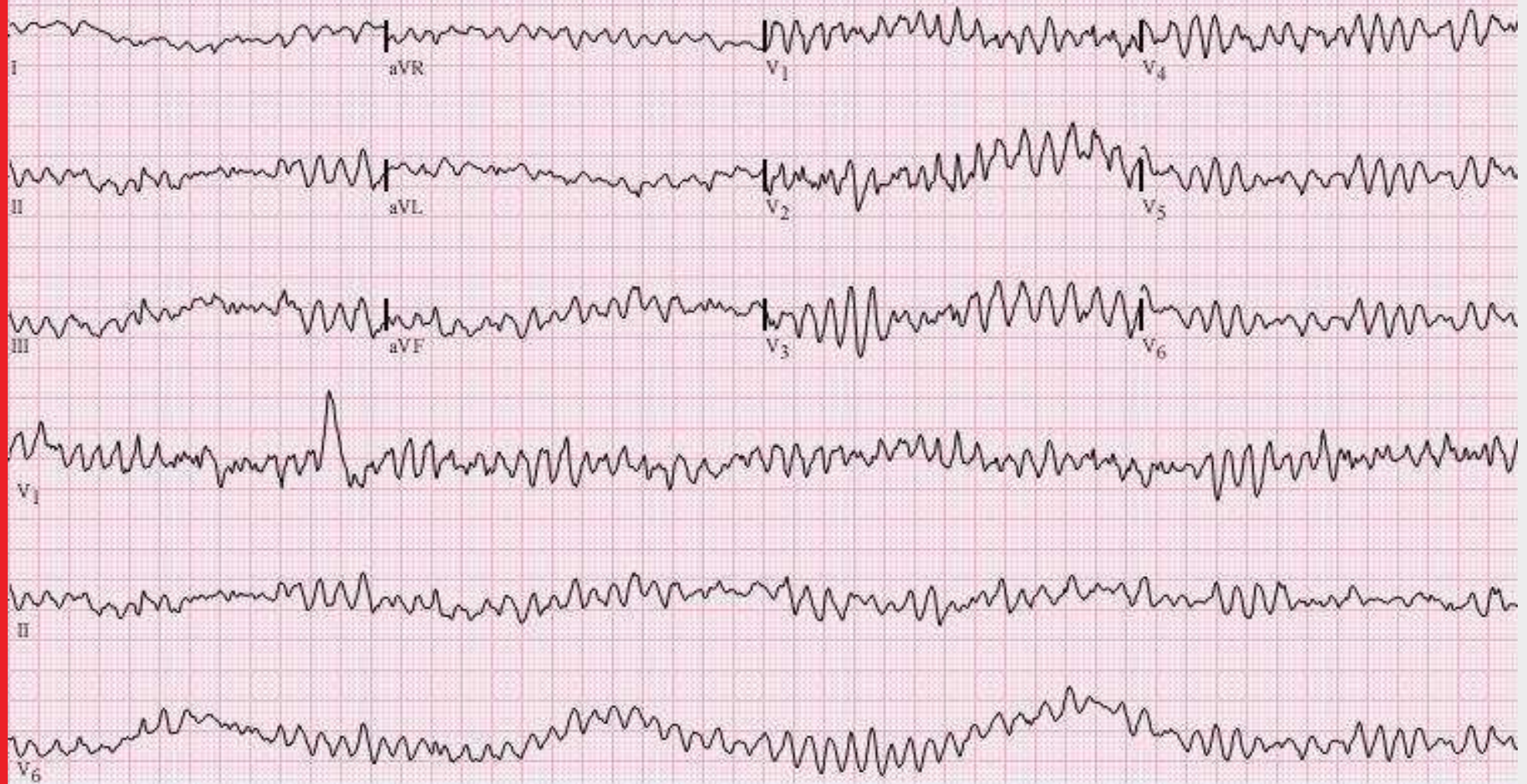

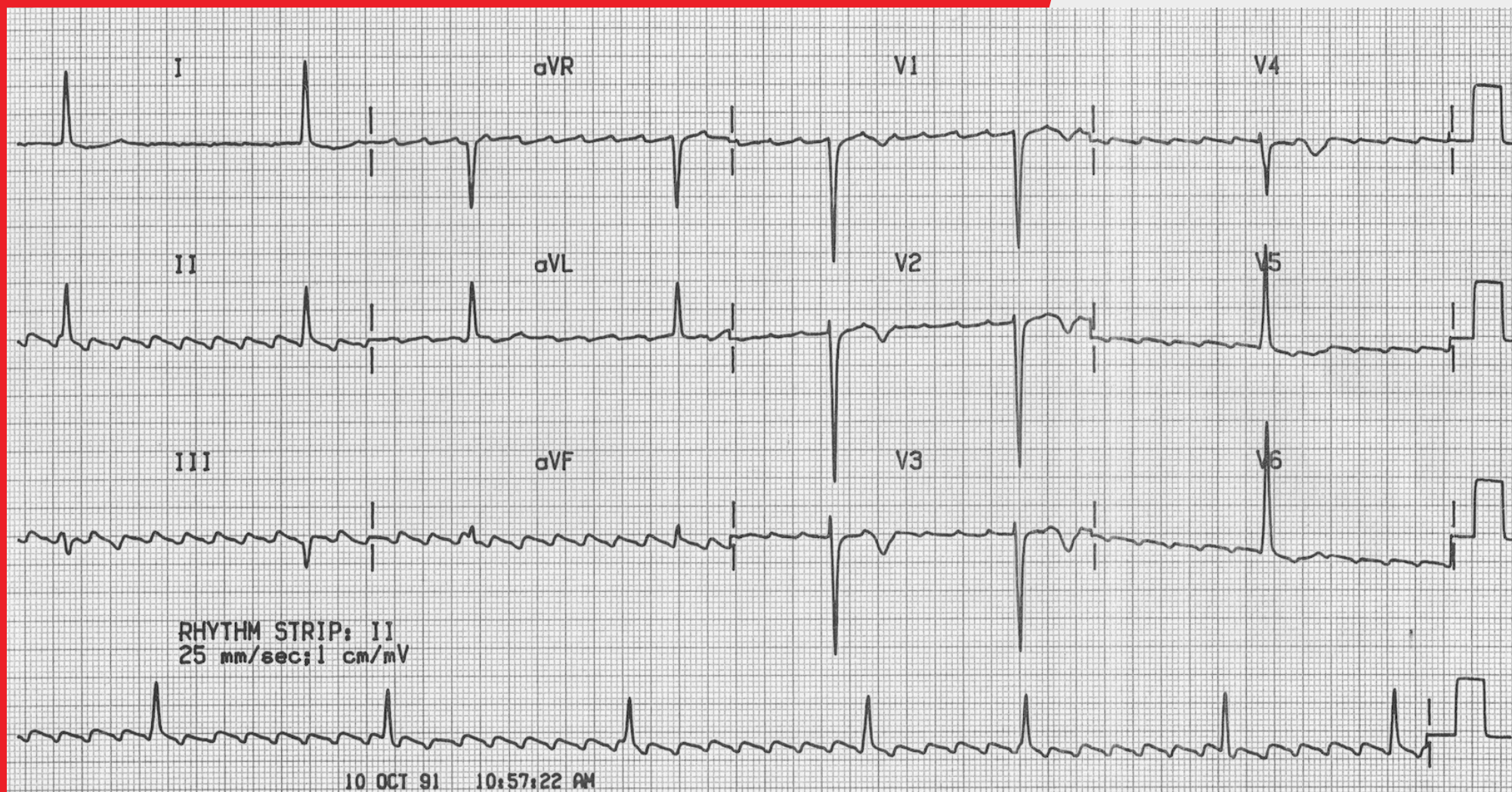

FLUTTER

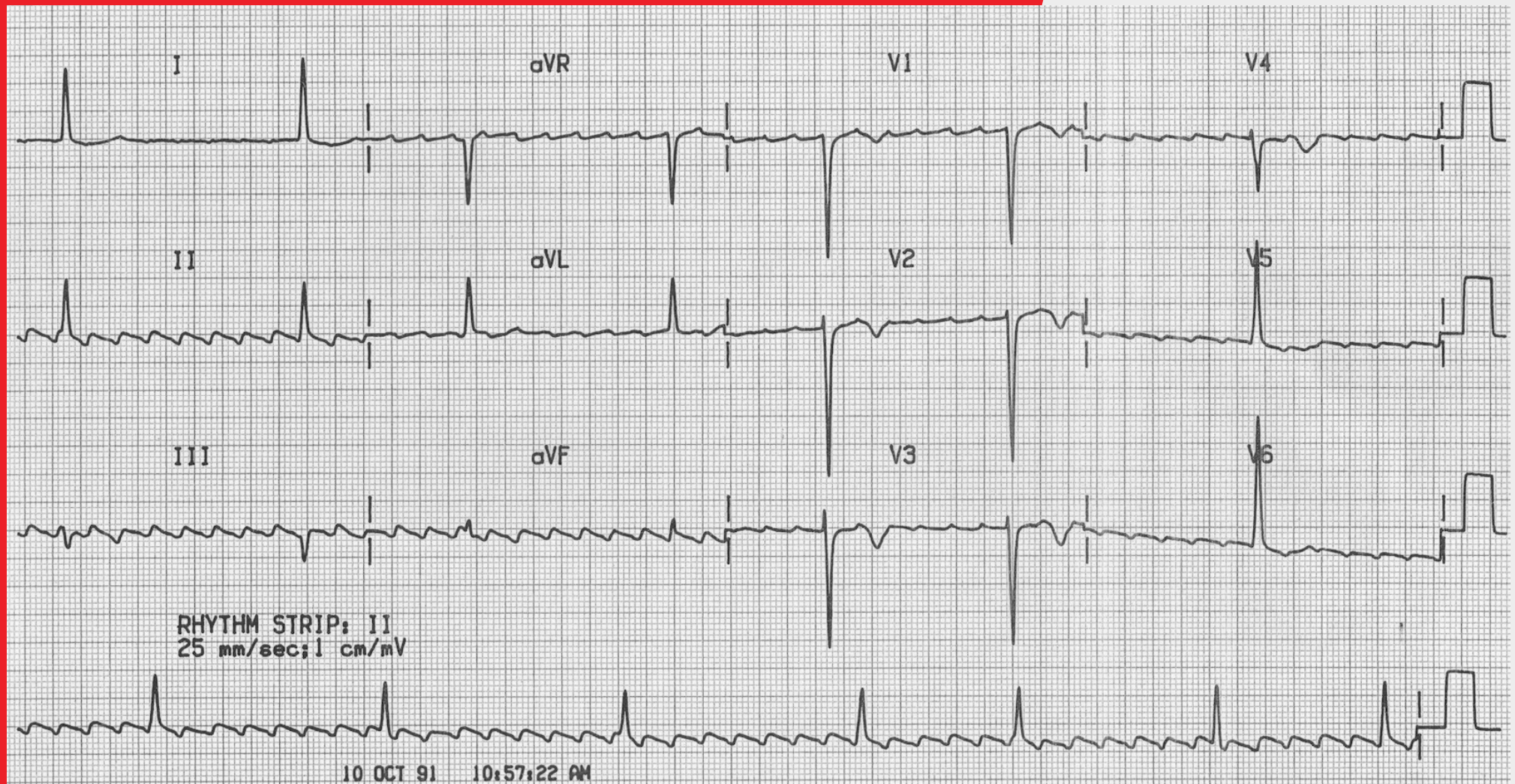

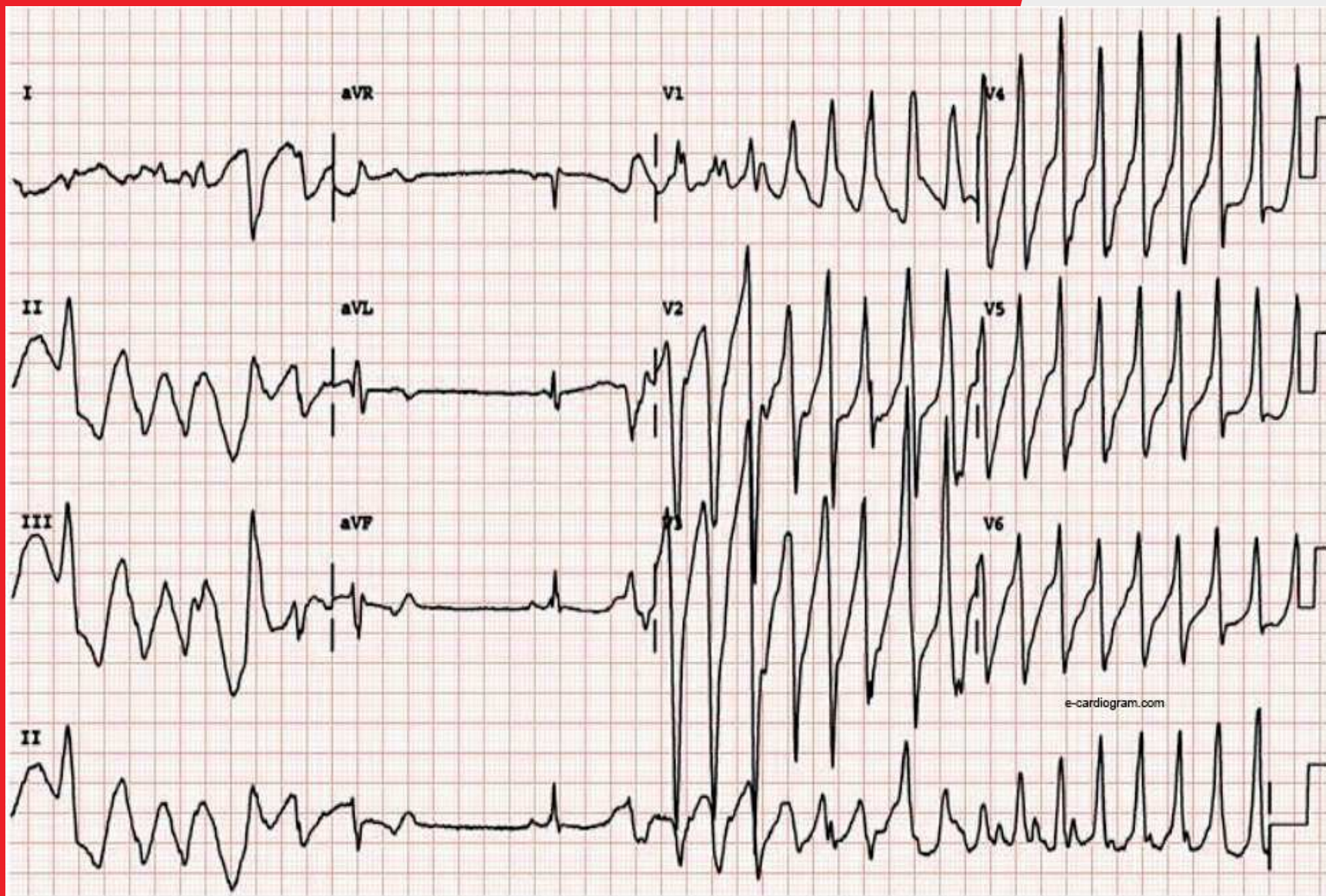

TORSADES DES POINTES



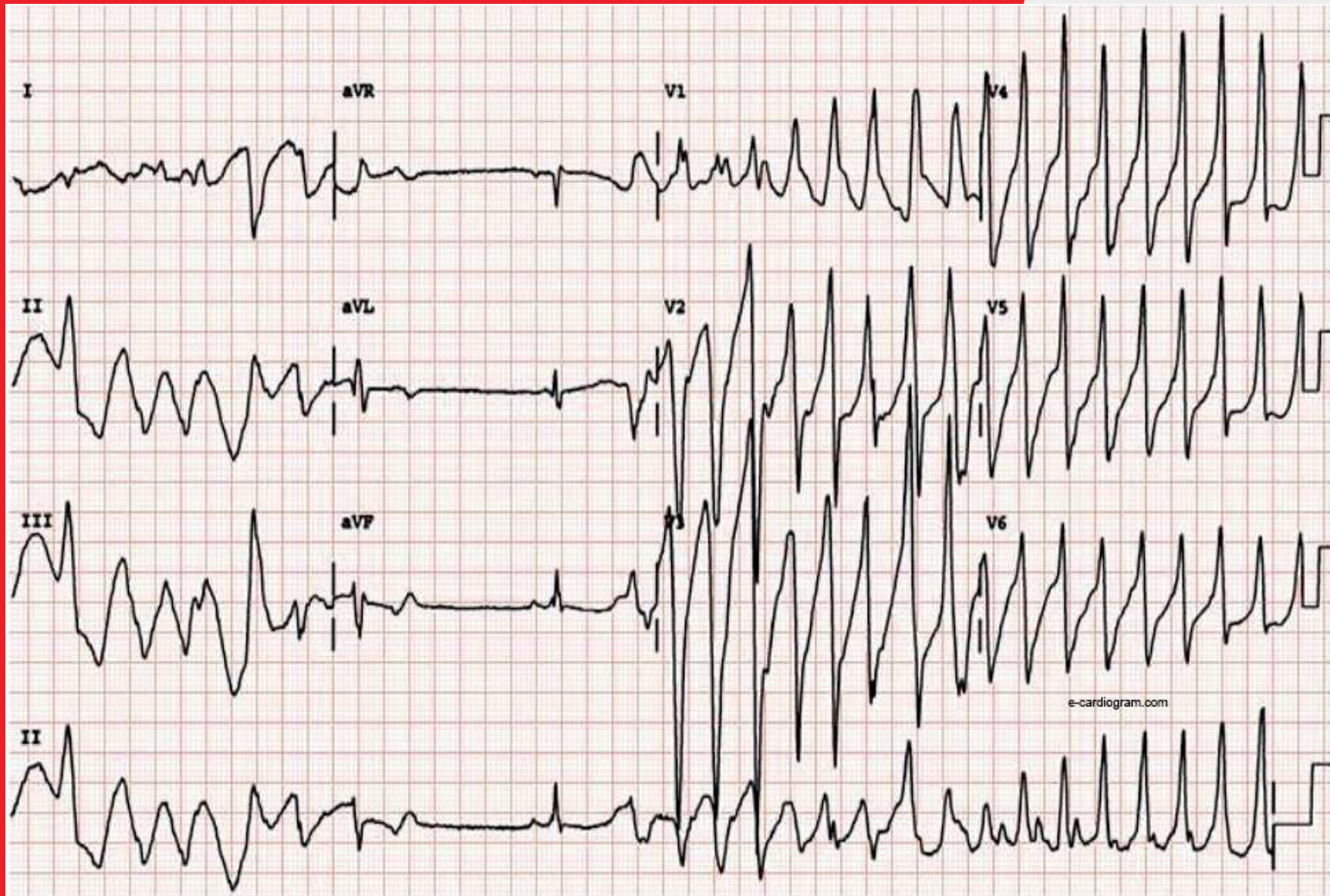

Torsades de Pointes



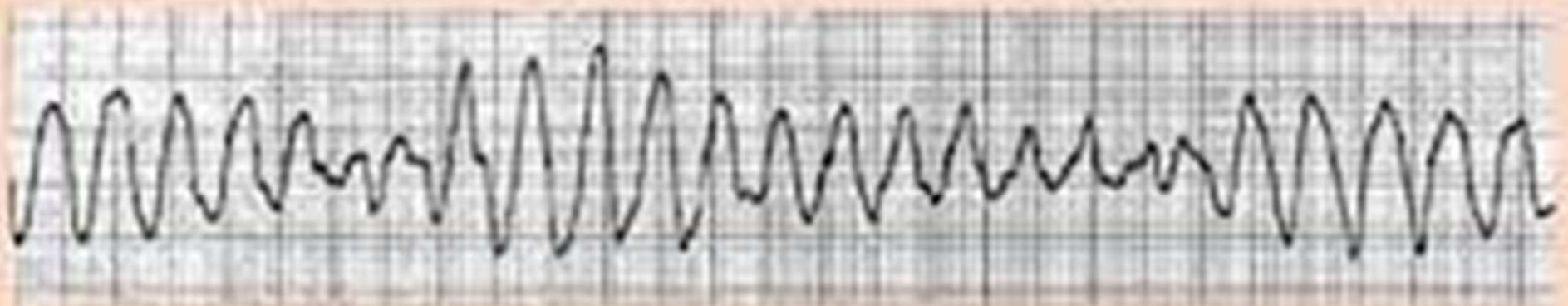

outline looks like a party streamer



BIBLIOGRAFÍA

- - Curso ECG Aldama
- - MyEKG.com
- - Asociación Española de Pediatría
- - CardioPapers.com

GRACIAS!

